

Patient Name: KUSHAL M	Age/Gender: 20Y/M	Patient ID: 3172415
Study Date: N/A	Ref. Doctor: zxcsdcsfesfescf	Accession No: 61308
Reported Date: 29/12/2025, 2:52:06 pm	Modality: CR	Body Part: CHEST

## CR CHEST REPORT

### History:

Patient presented with chest pain or trauma. Routine chest examination requested.

### Findings:

Lungs are clear bilaterally. Heart size within normal limits. No evidence of consolidation or pneumothorax. Bony thorax is intact.",

### Conclusion:

Normal chest radiograph. No acute pathology detected.

### Key Images:



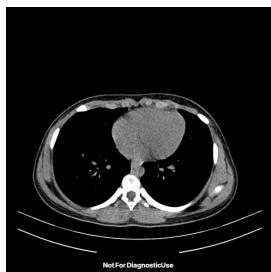

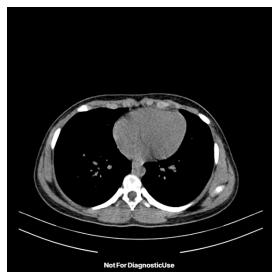

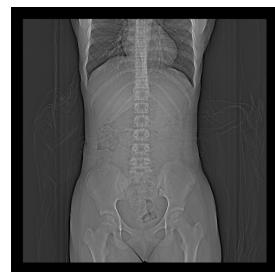

Reported By: sacxz

Approved By: csacas