

HOSPITAL NAME

Patient Name:	ASITH^BAISHNAB^29Y	Age / Gender:	-
Patient ID:	2271150	Accession No:	59092
Study Date / Time:	-	Ref. Doctor:	dcvdevev
Reported Date / Time:	23/12/2025, 3:18:11 pm	Modality:	CR
Body Part:	CHEST		-

RADIOLOGY REPORT**History:**

Patient presented with chest pain or trauma.
Routine chest examination requested.sdcwc

Findings:

Lungs are clear bilaterally. Heart size within normal limits. No evidence of consolidation or pneumothorax. Bony thorax is intact.",

IMAGES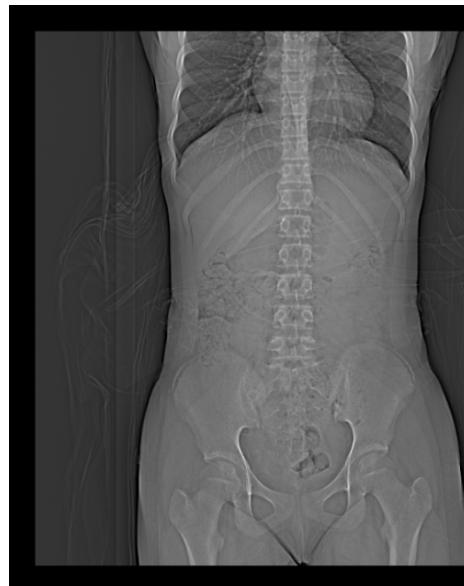 **Conclusion:**

Normal chest radiograph.
No acute pathology detected.