

HOSPITAL NAME

| | | | |
|-----------------------|------------------------|---------------|----------|
| Patient Name: | ASITH^BAISHNAB^29Y | Age / Gender: | - |
| Patient ID: | 2271150 | Accession No: | 59092 |
| Study Date / Time: | - | Ref. Doctor: | dcvdevev |
| Reported Date / Time: | 23/12/2025, 3:18:11 pm | Modality: | CR |
| Body Part: | CHEST | | - |

RADIOLOGY REPORT

History:
Patient presented with chest pain or trauma.
Routine chest examination requested.sdcwc

Findings:
Lungs are clear bilaterally. Heart size within normal limits. No evidence of consolidation or pneumothorax. Bony thorax is intact.",

IMAGES



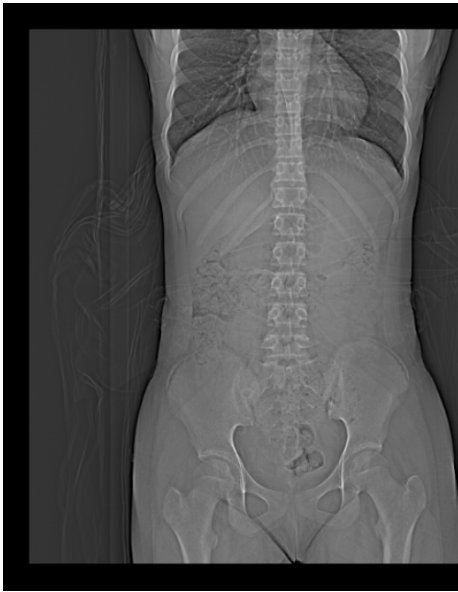

Conclusion:
Normal chest radiograph.
No acute pathology detected.