

Status =

| | | |
|---|------------------------------|----------------------------|
| Patient Name: ASITH^BAISHNAB^29 Y | Age/Gender: N/A/N/A | Patient ID: 2271150 |
| Study Date/Time: N/A | Ref. Doctor: dcvdevev | Accession No: 59092 |
| Reported Date/Time: 28/12/2025, 3:18:11 pm | Modality: CR | Body Part: CHEST |

CT REPORT

History

Patient presented with chest pain or trauma. Routine chest examination requested.sdcwc

Findings

Lungs are clear bilaterally. Heart size within normal limits. No evidence of consolidation or pneumothorax. Bony thorax is intact.",

Key Images:



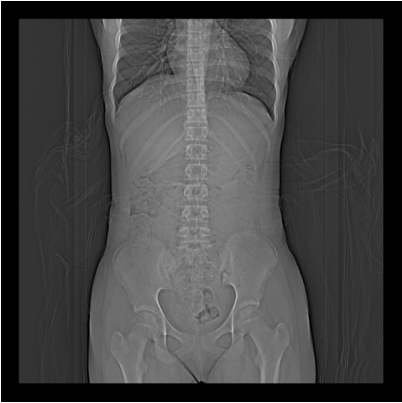

Conclusion

Normal chest radiograph. No acute pathology detected.

Reported By:

Approved By: