

**Status = FINAL**

Patient Name: ASITH^BAISHNAB^2 9Y	Age/Gender: N/A/N/A	Patient ID: 2271150
Study Date/Time: N/A	Ref. Doctor: dcvdevev	Accession No: 59092
Reported Date/Time: 23/12/2025, 3:18:11 pm	Modality: CR	Body Part: CHEST

**CT REPORT****History**

Patient presented with chest pain or trauma. Routine chest examination requested.sdcwc

**Findings**

Lungs are clear bilaterally. Heart size within normal limits. No evidence of consolidation or pneumothorax. Bony thorax is intact.",

**Key Images:**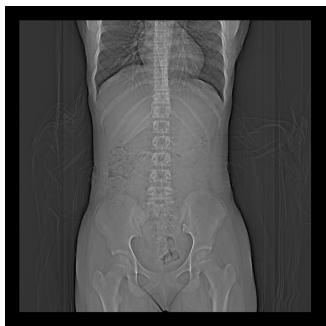 **Conclusion**

Normal chest radiograph. No acute pathology detected.