

**Status =**

<b>Patient Name:</b> ASITH^BAISHNAB^29 Y	<b>Age/Gender:</b> N/A/N/A	<b>Patient ID:</b> 2271150
<b>Study Date/Time:</b> N/A	<b>Ref. Doctor:</b> dcvdeev	<b>Accession No:</b> 59092
<b>Reported Date/Time:</b> 28/12/2025, 3:18:11 pm	<b>Modality:</b> CR	<b>Body Part:</b> CHEST

**CT REPORT****History**

Patient presented with chest pain or trauma. Routine chest examination requested.sdcwc

**Findings**

Lungs are clear bilaterally. Heart size within normal limits. No evidence of consolidation or pneumothorax. Bony thorax is intact.",

**Key Images:**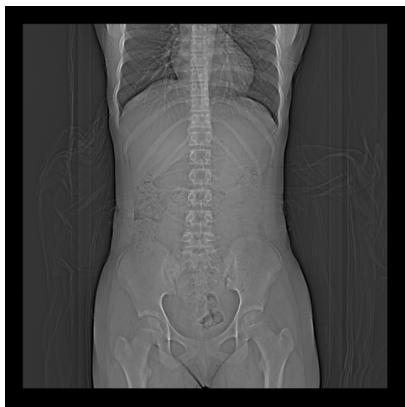 **Conclusion**

Normal chest radiograph. No acute pathology detected.

**Reported By:****Approved By:**