

Status = FINAL

Patient Name: ASITH^BAISHNAB^29Y	Age/Gender: N/A/N/A	Patient ID: 2271150
Study Date/Time: N/A	Ref. Doctor: dcvdevev	Accession No: 59092
Reported Date/Time: 23/12/2025, 3:18:1...	Modality: CR	Body Part: CHEST

CR REPORT

History:

Patient presented with chest pain or trauma. Routine chest examination requested.sdcwc

Findings:

Lungs are clear bilaterally. Heart size within normal limits. No evidence of consolidation or pneumothorax. Bony thorax is intact.",

Key Images:



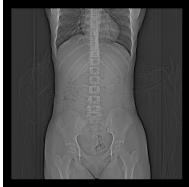

Conclusion:

Normal chest radiograph. No acute pathology detected.

Reported By:

Approved By: