

Status = FINAL

| | | |
|---|-----------------------|---------------------|
| Patient Name: ASITH^BAISHNAB^29Y | Age/Gender: N/A/N/A | Patient ID: 2271150 |
| Study Date/Time: N/A | Ref. Doctor: dcvdevev | Accession No: 59092 |
| Reported Date/Time: 23/12/2025, 3:18:1... | Modality: CR | Body Part: CHEST |

CR CHEST REPORT

History:

Patient presented with chest pain or trauma. Routine chest examination requested.sdcwc

Findings:

Lungs are clear bilaterally. Heart size within normal limits. No evidence of consolidation or pneumothorax. Bony thorax is intact.",

Key Images:



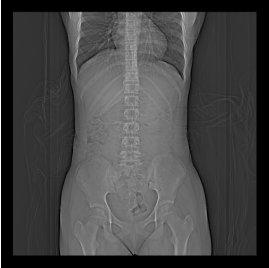

Conclusion:

Normal chest radiograph. No acute pathology detected.

Reported By:

Approved By: