

**Status = FINAL**

|  |                              |                            |
|--|------------------------------|----------------------------|
| <b>Patient Name:</b> ASITH^BAISHNAB^29Y          | <b>Age/Gender:</b> N/A/N/A   | <b>Patient ID:</b> 2271150 |
| <b>Study Date/Time:</b> N/A                      | <b>Ref. Doctor:</b> dcvdevev | <b>Accession No:</b> 59092 |
| <b>Reported Date/Time:</b> 23/12/2025, 3:18:1... | <b>Modality:</b> CR          | <b>Body Part:</b> CHEST    |

## CR CHEST REPORT

### History:

Patient presented with chest pain or trauma. Routine chest examination requested.sdcwc

### Findings:

Lungs are clear bilaterally. Heart size within normal limits. No evidence of consolidation or pneumothorax. Bony thorax is intact.",

### Key Images:



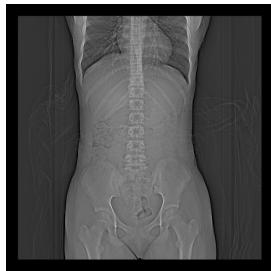

### Conclusion:

Normal chest radiograph. No acute pathology detected.

**Reported By:** vedvcd

**Approved By:** vdecvsd