

Status : FINAL

HOSPITAL NAME

Patient Name:	MAHENDRA KUMAR 31Y/M	Age / Gender:	
Patient ID:	3157282	Accession No:	30077
Study Date / Time:		Ref. Doctor:	dcdv
Reported Date / Time:	Tue Dec 23 2025 15:39:04 GMT	Modality:	(Standard Time) CT
Body Part:	HEAD		

RADIOLOGY REPORT

History:
dscdcvd

Findings:
dsvd

IMAGES



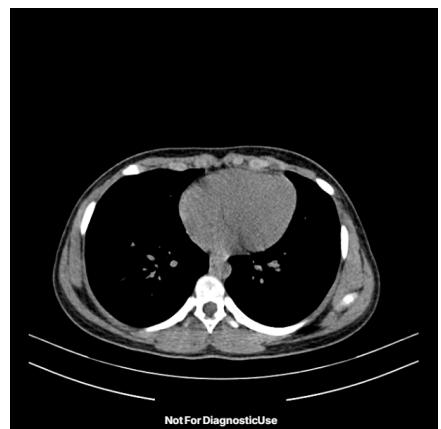

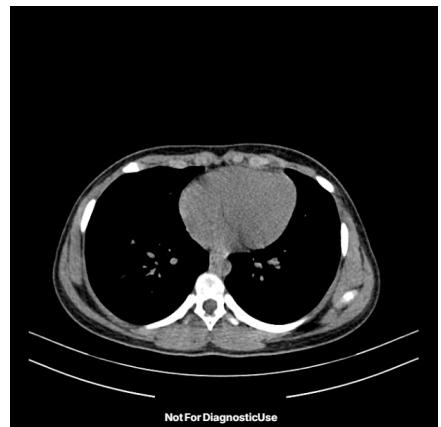

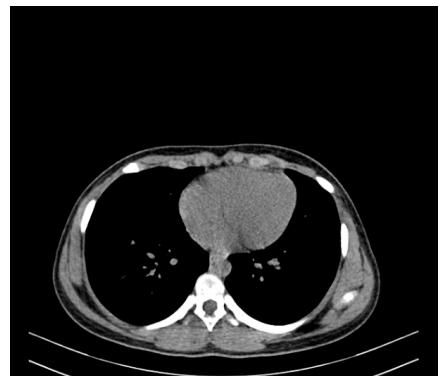

Conclusion:
dddssd