Status = FINAL

Patient Name: MAHENDRA KUMAR…	**Age/Gender:** N/A/N/A	**Patient ID:** 3157282
Study Date/Time: N/A	**Ref. Doctor:** dcvdv	**Accession No:** 30077
Reported Date/Time: 23/12/2025, 3:39:0…	**Modality:** CT	**Body Part:** HEAD

CT REPORT

History:
dscdcvd

Findings:
dsvd

Key Images:

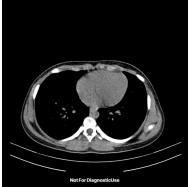

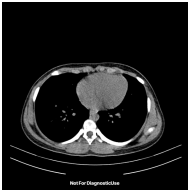

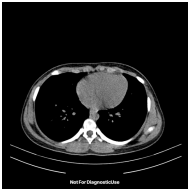

Conclusion:
dddssd

Reported By: **Approved By:**