

**Status = ADDENDUM | Reason: Amended findings**

<b>Patient Name:</b> MAHENDRA KUMAR...	<b>Age/Gender:</b> N/A/N/A	<b>Patient ID:</b> 3157282
<b>Study Date/Time:</b> N/A	<b>Ref. Doctor:</b> dcvdv	<b>Accession No:</b> 30077
<b>Reported Date/Time:</b> 23/12/2025, 5:53:5...	<b>Modality:</b> CT	<b>Body Part:</b> HEAD

## CT HEAD REPORT

### History:

dscdcvd

### Findings:

dsvd

### Key Images:



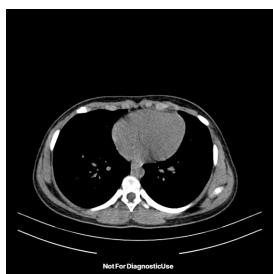

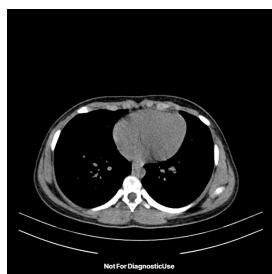

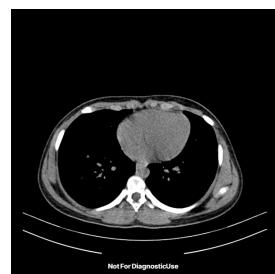

### Conclusion:

dddssd

**Reported By:** dscds

**Approved By:** vdvcsv