

Status = ADDENDUM | Reason: Amended findings

Patient Name: MAHENDRA KUMAR...	Age/Gender: N/A/N/A	Patient ID: 3157282
Study Date/Time: N/A	Ref. Doctor: dcvdv	Accession No: 30077
Reported Date/Time: 23/12/2025, 5:53:5...	Modality: CT	Body Part: HEAD

CT HEAD REPORT

History:

dscdcvd

Findings:

dsvd

Key Images:



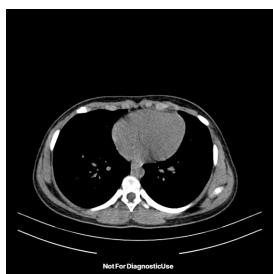

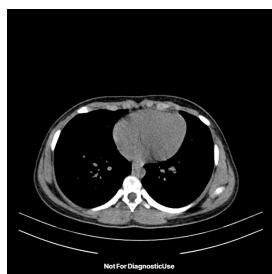

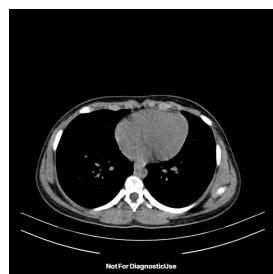

Conclusion:

dddssd

Reported By: dscds

Approved By: vdvcsv