

| | | |
|--------------------------------------------------|----------------------------|----------------------------|
| Patient Name: MAHENDRA KUMAR... | Age/Gender: N/A/N/A | Patient ID: 3157282 |
| Study Date/Time: N/A | Ref. Doctor: dcvdv | Accession No: 30077 |
| Reported Date/Time: 23/12/2025, 5:53:5... | Modality: CT | Body Part: HEAD |

CT HEAD REPORT

History:

dscdcvd

Findings:

dsvd

Key Images:



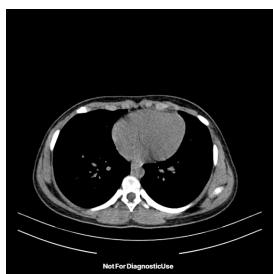

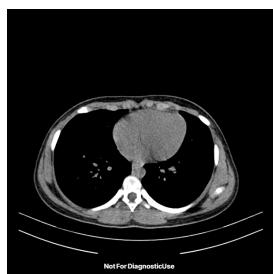

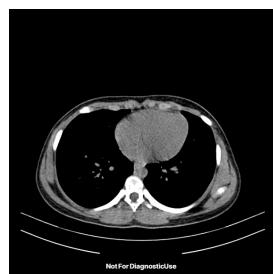

Conclusion:

dddssd

Reported By: dscds

Approved By: vdvcsv