

**STATUS: FINAL REPORT**

Patient Name: ASITH^BAISHNAB^29Y	Age/Gender: /	Patient ID: 2271150
Study Date: N/A	Accession: 59092	Modality: CR
Report Date: 23/12/2025, 3:18:11 pm	Body Part: CHEST	Ref. Doctor: dcvdevev

**CR CHEST REPORT****CLINICAL HISTORY**

Patient presented with chest pain or trauma. Routine chest examination requested.sdcwc

**FINDINGS**

Lungs are clear bilaterally. Heart size within normal limits. No evidence of consolidation or pneumothorax. Bony thorax is intact.",

**IMPRESSION / CONCLUSION**

Normal chest radiograph. No acute pathology detected.

**KEY IMAGES:**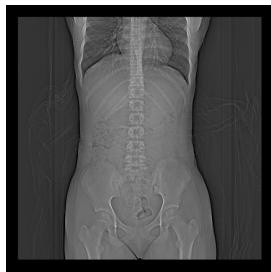 **Reported By:** vedvcv**Approved By:** vdecvsd