

**Status = FINAL**

<b>Patient Name:</b> ASITH^BAISHNAB^29Y	<b>Age/Gender:</b> N/A/N/A	<b>Patient ID:</b> 2271150
<b>Study Date:</b> N/A	<b>Ref. Doctor:</b> devdevev	<b>Accession No:</b> 59092
<b>Reported Date:</b> 23/12/2025, 3:18:11 pm	<b>Modality:</b> CR	<b>Body Part:</b> CHEST

## CR CHEST REPORT

### History:

Patient presented with chest pain or trauma. Routine chest examination requested.sdcwc

### Findings:

Lungs are clear bilaterally. Heart size within normal limits. No evidence of consolidation or pneumothorax. Bony thorax is intact.",

### Conclusion:

Normal chest radiograph. No acute pathology detected.

### Key Images:



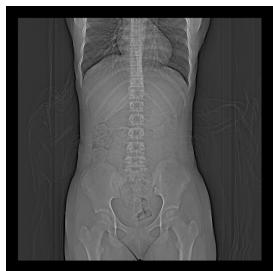

**Reported By:** vedvcd

**Approved By:** vdecvsd