

Status: FINAL

| | | |
|--|----------------------------|---------------------|
| Patient Name: SHIVARAJ T | Age/Gender: 35Y | Patient ID: 3156059 |
| Study Date: N/A | Ref. Doctor: scdsdcscsfsdv | Accession No: 59879 |
| Reported Date: 29/12/2025, 12:51:29 pm | Modality: CR | Body Part: CHEST |

CR CHEST REPORT

History:

Patient presented with chest pain or trauma. Routine chest examination requested.

Findings:

Lungs are clear bilaterally. Heart size within normal limits. No evidence of consolidation or pneumothorax. Bony thorax is intact.",

Conclusion:

Normal chest radiograph. No acute pathology detected.

Key Images:



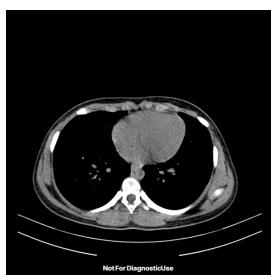

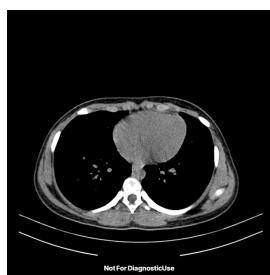

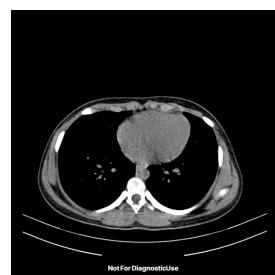

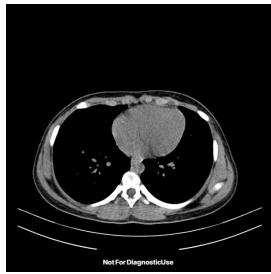

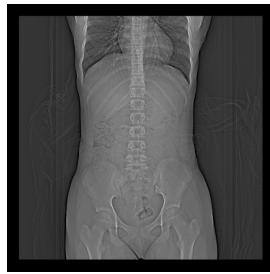

Reported By: scs

Approved By: cvdsvcdscxs