

Patient Name: SHIVARAJ T	Age/Gender: 35Y	Patient ID: 3156059
Study Date: N/A	Ref. Doctor: scdsdcscsfsdv	Accession No: 59879
Reported Date: 29/12/2025, 12:51:29 pm	Modality: CR	Body Part: CHEST

CR CHEST REPORT

History:

Patient presented with chest pain or trauma. Routine chest examination requested.

Findings:

Lungs are clear bilaterally. Heart size within normal limits. No evidence of consolidation or pneumothorax. Bony thorax is intact.",

Conclusion:

Normal chest radiograph. No acute pathology detected.

Key Images:



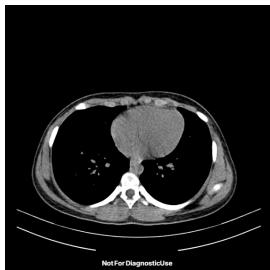

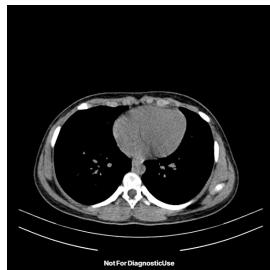

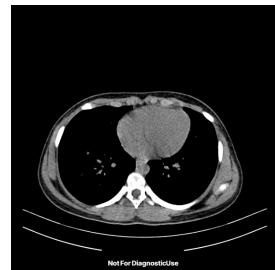

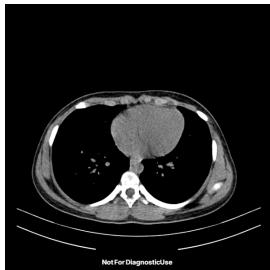

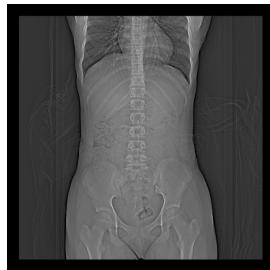

Reported By: scs

Approved By: cvdsvcdscxs