

STATUS: ADDENDUM **REASON:** No reason specified

Patient Name: ASITH^BAISHNAB^29Y	Age/Gender: /	Patient ID: 2271150
Study Date: N/A	Accession: 59092	Modality: CR
Report Date: 23/12/2025, 3:31:43 pm	Body Part: CHEST	Ref. Doctor: dcvdevev

CR CHEST REPORT

CLINICAL HISTORY

Patient presented with chest pain or trauma. Routine chest examination requested.sdcwcxcvdsvdexc

FINDINGS

Lungs are clear bilaterally. Heart size within normal limits. No evidence of consolidation or pneumothorax. Bony thorax is intact.",

IMPRESSION / CONCLUSION

Normal chest radiograph. No acute pathology detected.

KEY IMAGES:



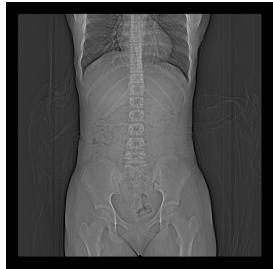

Reported By: vedvc

Approved By: vdecvsd