

Patient Name: ASITH^BAISHNAB^29Y	Age/Gender: N/A/N/A	Patient ID: 2271150
Study Date: N/A	Ref. Doctor: dcvdevev	Accession No: 59092
Reported Date: 23/12/2025, 3:31:43 pm	Modality: CR	Body Part: CHEST

## CR CHEST REPORT

### History:

Patient presented with chest pain or trauma. Routine chest examination requested.sdcwcxcvdsvdcxc

### Findings:

Lungs are clear bilaterally. Heart size within normal limits. No evidence of consolidation or pneumothorax. Bony thorax is intact.",

### Conclusion:

Normal chest radiograph. No acute pathology detected.

### Key Images:



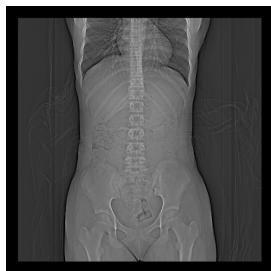

Reported By: vedvc

Approved By: vdecvsd