

Status = FINAL

Patient Name: MAHENDRA KUMAR	Age/Gender: 31Y/M	Patient ID: 3157282
Study Date: N/A	Ref. Doctor: dcvdv	Accession No: 30077
Reported Date: 23/12/2025, 3:39:04 pm	Modality: CT	Body Part: HEAD

CT HEAD REPORT

History:

dscdcvd

Findings:

dsvd

Conclusion:

dddssd

Key Images:



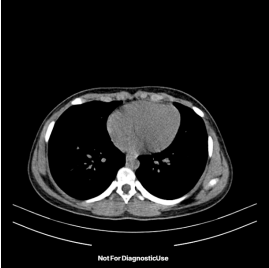

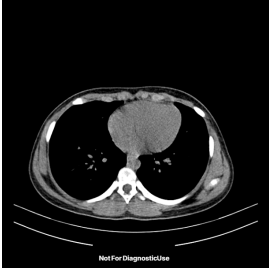

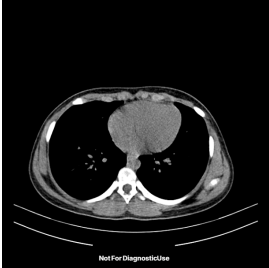

Reported By: dscls

Approved By: vdvcsd