

Patient Name: MAHENDRA KUMAR	Age/Gender: 31Y/M	Patient ID: 3157282
Study Date: N/A	Ref. Doctor: dcvdv	Accession No: 30077
Reported Date: 23/12/2025, 3:39:04 pm	Modality: CT	Body Part: HEAD

## CT HEAD REPORT

**History:**

dscdcvd

**Findings:**

dsvd

**Conclusion:**

dddssd

**Key Images:**

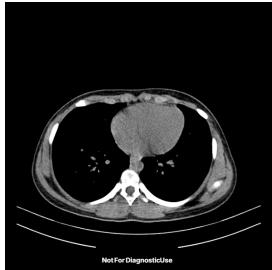

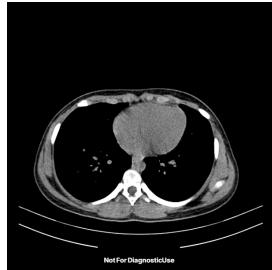

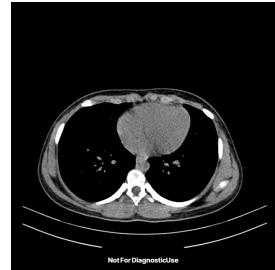

Reported By: dscds

Approved By: vdvcsv