

STATUS: ADDENDUM **REASON:** No reason specified

Patient Name: MAHENDRA KUMAR 31Y/M	Age/Gender: /	Patient ID: 3157282
Study Date: N/A	Accession: 30077	Modality: CT
Report Date: 23/12/2025, 5:53:59 pm	Body Part: HEAD	Ref. Doctor: dcvdv

CT HEAD REPORT

CLINICAL HISTORY

dscdcvd

FINDINGS

dsvd

IMPRESSION / CONCLUSION

dddssd

KEY IMAGES:



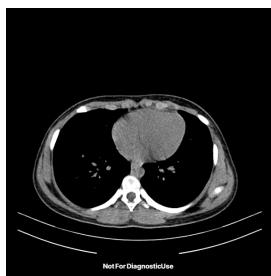

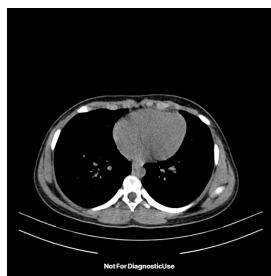

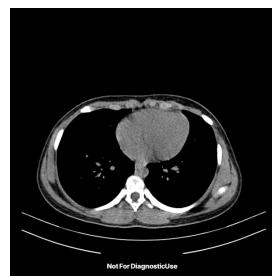

Reported By: dscds

Approved By: vdvcsv