

<b>Patient Name:</b> MAHENDRA KUMAR	<b>Age/Gender:</b> 31Y/M	<b>Patient ID:</b> 3157282
<b>Study Date:</b> N/A	<b>Ref. Doctor:</b> dcvdv	<b>Accession No:</b> 30077
<b>Reported Date:</b> 23/12/2025, 5:53:59 pm	<b>Modality:</b> CT	<b>Body Part:</b> HEAD

## CT HEAD REPORT

### History:

dscdcvd

### Findings:

dsvd

### Conclusion:

dddssd

### Key Images:



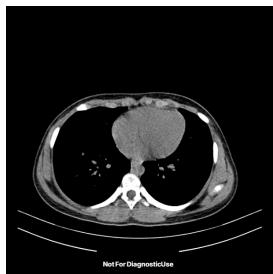

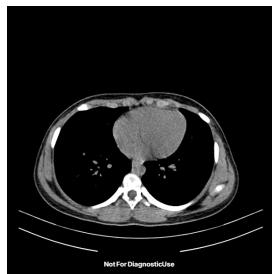

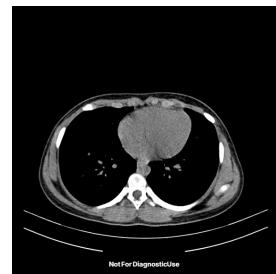

**Reported By:** dscds

**Approved By:** vdvsd