

| | | |
|---------------------------------------|--------------------|---------------------|
| Patient Name: MAHENDRA KUMAR | Age/Gender: 31Y/M | Patient ID: 3157282 |
| Study Date: N/A | Ref. Doctor: dcvdv | Accession No: 30077 |
| Reported Date: 23/12/2025, 5:53:59 pm | Modality: CT | Body Part: HEAD |

CT HEAD REPORT

History:

dscdcvd

Findings:

dsvd

Conclusion:

dddssd

Key Images:



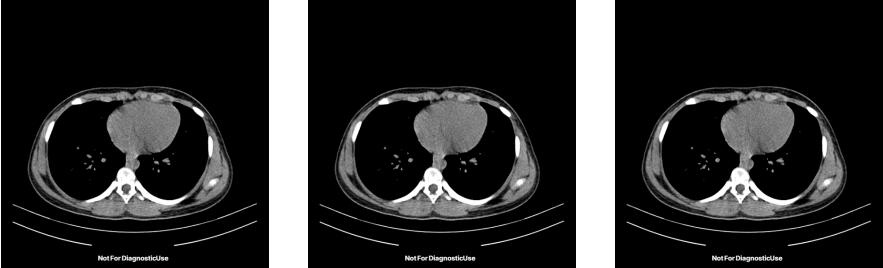

Reported By: dscds

Approved By: vdvcsd