

# HOSPITAL NAME

## FINAL REPORT

Patient Name: ASITH^BAISHNAB^29Y	Age / Gender: /	Patient ID: 2271150
Study Date / Time:	Ref. Doctor: dcvdevev	Accession No: 59092
Reported Date / Time:	Modality: CR	Body Part: CHEST
Status: Final		

## RADIOLOGY REPORT

**History:**

Patient presented with chest pain or trauma. Routine chest examination requested.sdcwc

**Findings:**

Lungs are clear bilaterally. Heart size within normal limits. No evidence of consolidation or pneumothorax. Bony thorax is intact.",

**Conclusion:**

Normal chest radiograph. No acute pathology detected.

## IMAGES



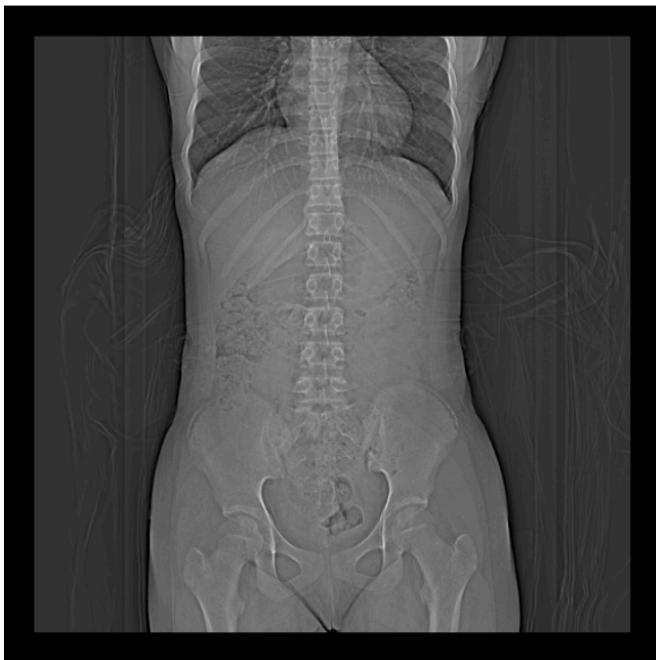

Reported By: vedvcv

Approved By: vdecvsd