

HOSPITAL NAME

FINAL REPORT

| | | |
|------------------------------------|--------------------|---------------------|
| Patient Name: MAHENDRA KUMAR 31Y/M | Age / Gender: / | Patient ID: 3157282 |
| Study Date / Time: | Ref. Doctor: dcvdv | Accession No: 30077 |
| Reported Date / Time: | Modality: CT | Body Part: HEAD |
| Status: Final | | |

RADIOLOGY REPORT

History:

dscdcvd

Findings:

dsvd

Conclusion:

dddssd

IMAGES





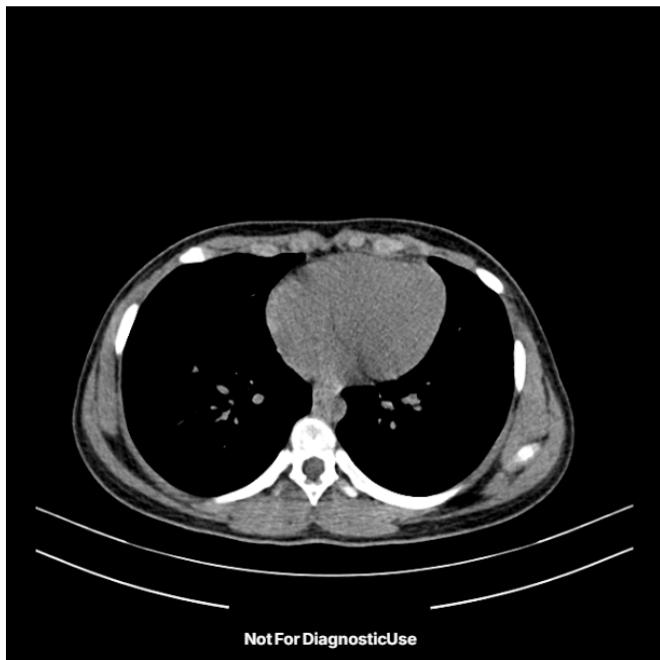

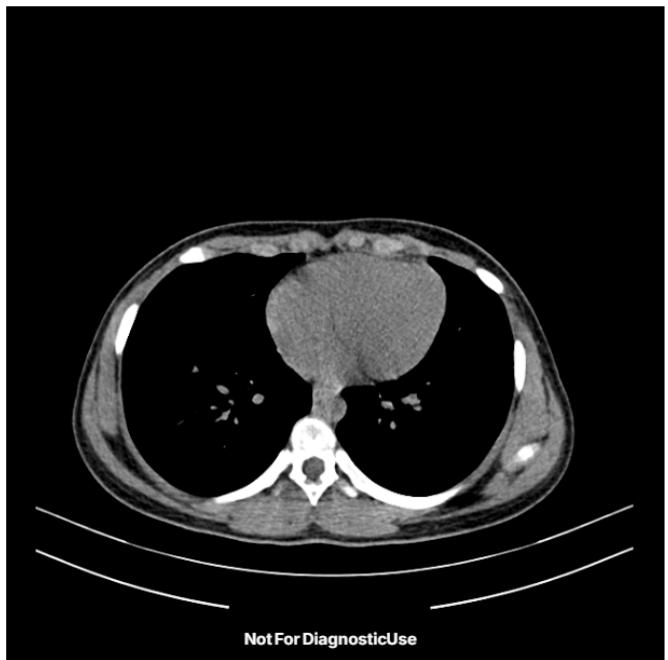

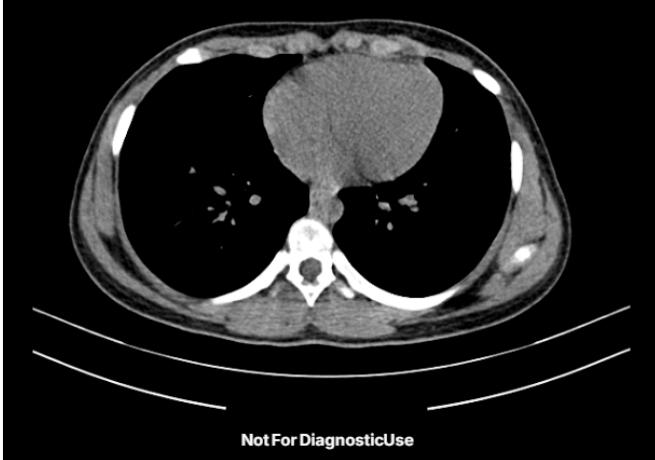

Not For Diagnostic Use

Reported By: dscds

Approved By: vdvcsd