

# HOSPITAL NAME

<b>Patient Name:</b> ASITH^BAISHNAB^29Y	<b>Patient ID:</b> 2271150	<b>Accession:</b> 59092
<b>Modality:</b> CR	<b>Body Part:</b> CHEST	<b>Status:</b> Final

## RADIOLOGY REPORT

**History:**  
Patient presented with chest pain or trauma. Routine chest examination requested.sdcwc

**Findings:**  
Lungs are clear bilaterally. Heart size within normal limits. No evidence of consolidation or pneumothorax. Bony thorax is intact.",

**Conclusion:**  
Normal chest radiograph. No acute pathology detected.

## IMAGES



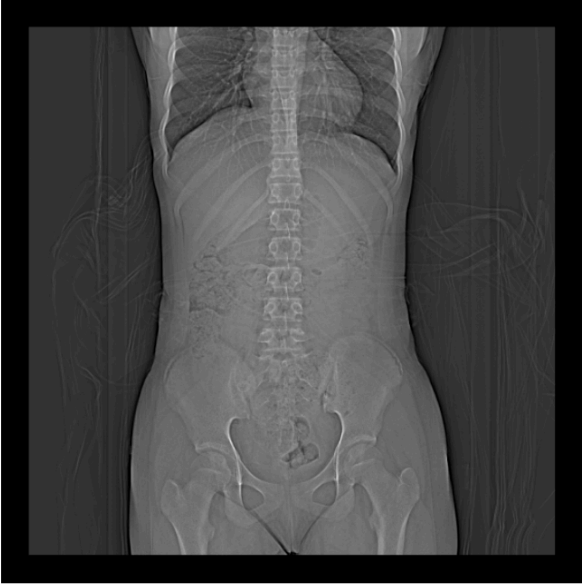

**Reported By:** vedvcd

**Approved By:** vdecvsd