

HOSPITAL NAME

Patient Name: MAHENDRA KUMAR 31Y/M	Patient ID: 3157282	Accession: 30077
Modality: CT	Body Part: HEAD	Status: Final

RADIOLOGY REPORT

History:

dscdcvd

Findings:

dsvd

Conclusion:

dddsss

IMAGES



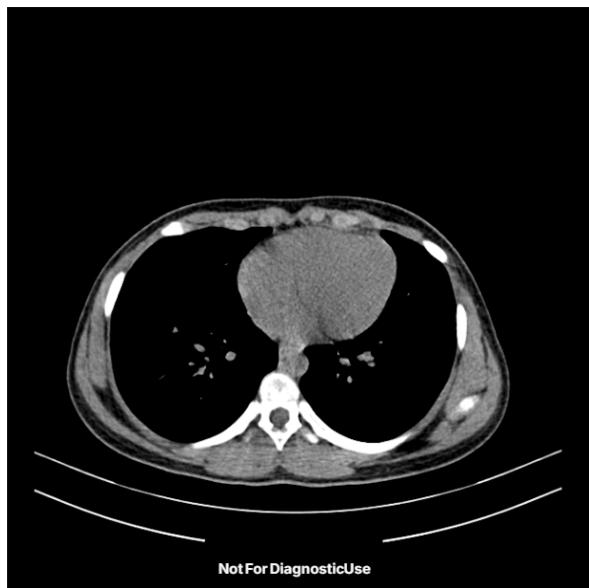

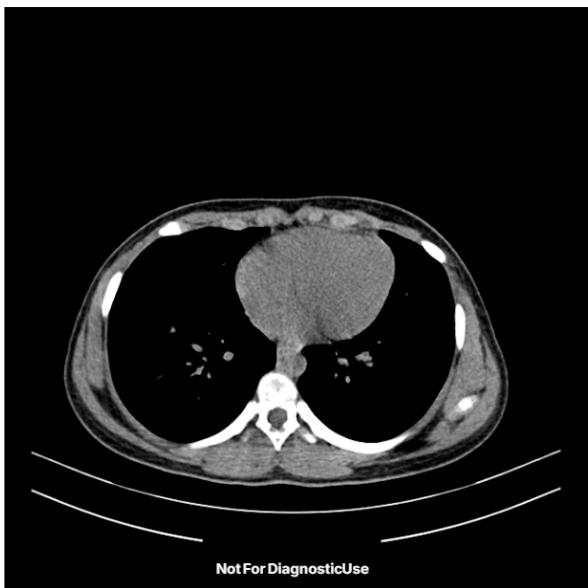

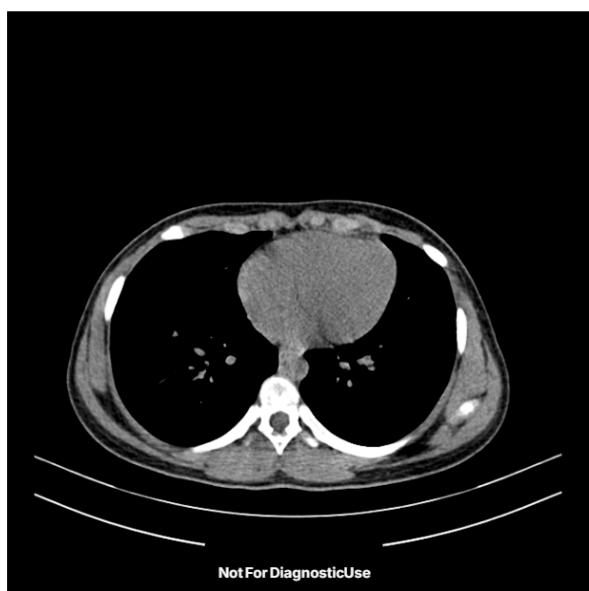

Reported By: dscds

Approved By: vdvcSD