

**Status: FINAL**

<b>Patient Name:</b> KUSHAL M	<b>Age/Gender:</b> 20Y/M	<b>Patient ID:</b> 3172415
<b>Study Date:</b> N/A	<b>Ref. Doctor:</b> zxcsdcsfesfescf	<b>Accession No:</b> 61308
<b>Reported Date:</b> 29/12/2025, 2:52:06 pm	<b>Modality:</b> CR	<b>Body Part:</b> CHEST

## CR CHEST REPORT

### History:

Patient presented with chest pain or trauma. Routine chest examination requested.

### Findings:

Lungs are clear bilaterally. Heart size within normal limits. No evidence of consolidation or pneumothorax. Bony thorax is intact.",

### Conclusion:

Normal chest radiograph. No acute pathology detected.

### Key Images:



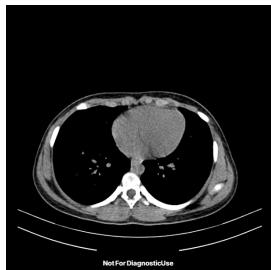

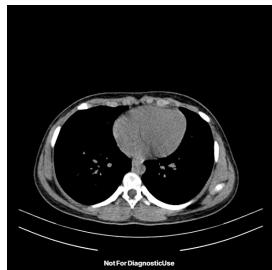

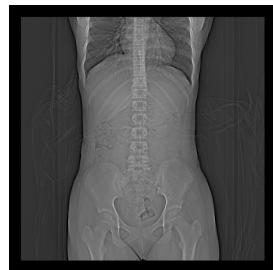

**Reported By:** sacxz

**Approved By:** csacas