

Patient Name: NIRMALA V	Age/Gender: 43Y/F	Patient ID: 3185599
Study Date: N/A	Ref. Doctor: xyz	Accession No: 61343
Reported Date: 9/1/2026, 11:22:03 am	Modality: CR	Body Part: CHEST

CR CHEST REPORT

History:

Patient presented with chest pain or trauma. Routine chest examination requested.

Findings:

Lungs are clear bilaterally. Heart size within normal limits. No evidence of consolidation or pneumothorax. Bony thorax is intact.",

Conclusion:

Normal chest radiograph. No acute pathology detected.

Key Images:



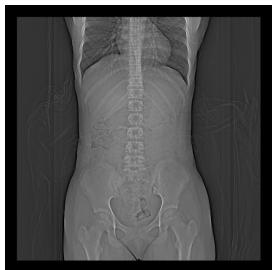

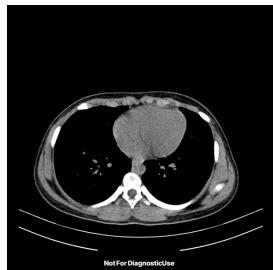

Reported By: reewq

Approved By: fewdwe