

Original Image

GradCAM

BS Image

BS GradCAM

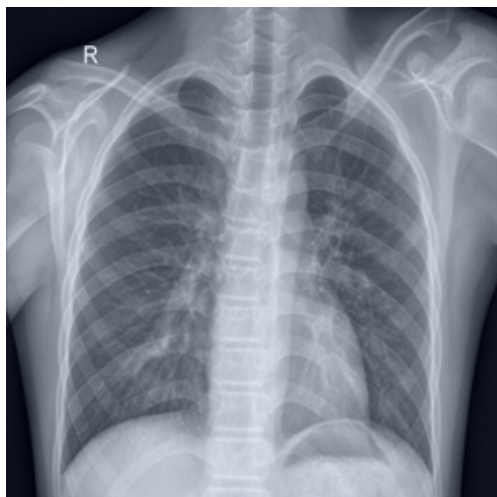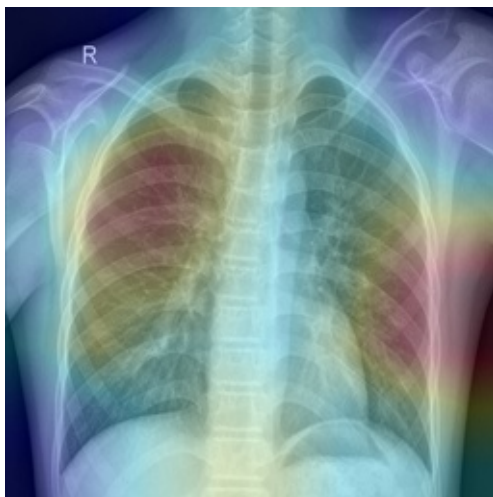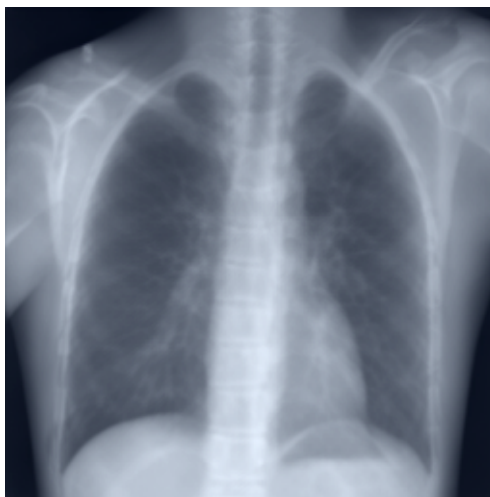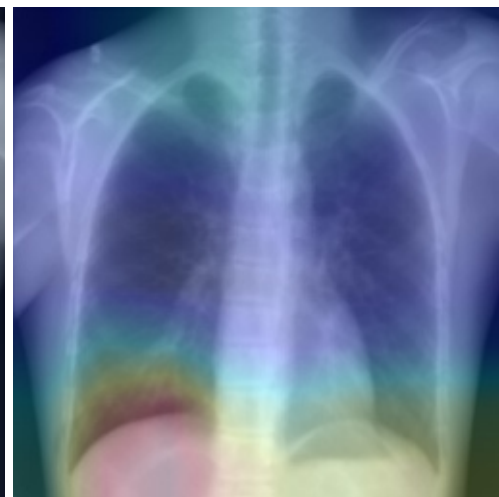

(a) Normal case: A CXR of a normal person without pneumonia

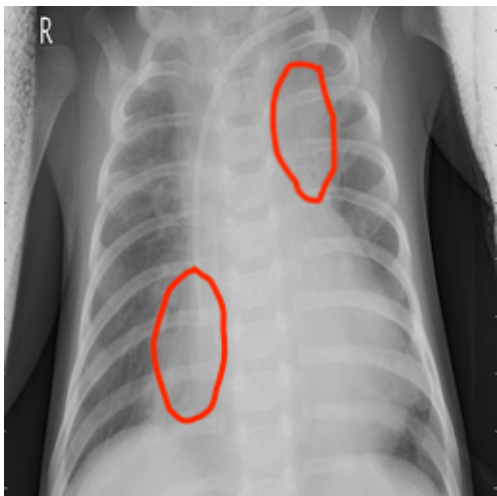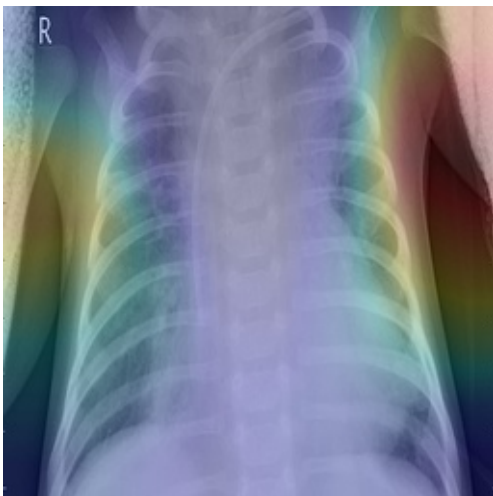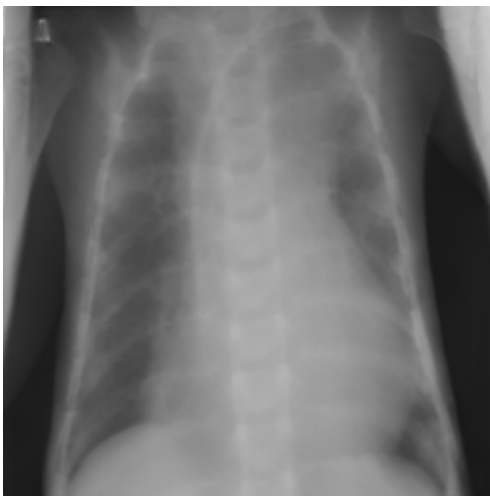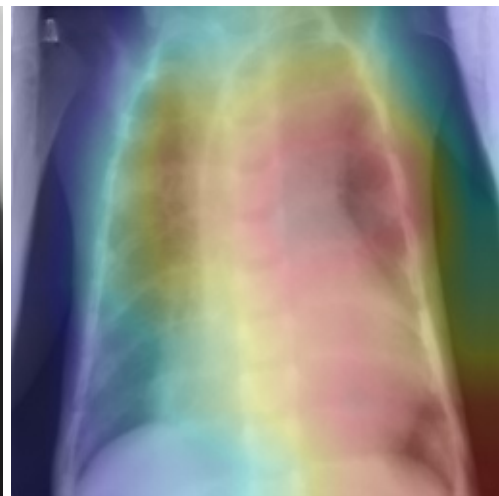

(b) Pneumonia case: A CXR of a patient with pneumonia, the red curves are pneumonia lesions location marked by radiologist