

Hx OF SITUS INVERSIS



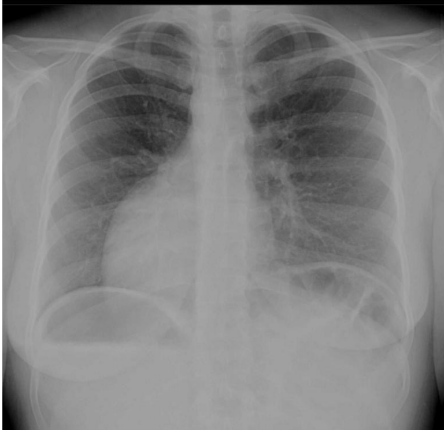

A chest X-ray with no obvious abnormalities in the lung fields. Domain-specific factuality hallucinations occur when the model fabricates findings such as pleural effusion or cardiomegaly that contradict the actual radiological evidence.