

DIGITAL PATHOLOGY AI SCREENING REPORT

Attention Augmented Residual Deep Learning Framework for Lymphoma Detection

Case Reference: CASE-F152E75A	Date/Time: 2026-09-03 05:46:41.944850
Uploaded File: sj-04-3077-R2_003.tif	Confidence Threshold: 50%

Screening Status:	LYMPHOMA DETECTED
Classification Subtype:	Mantle Cell Lymphoma
Model Confidence:	62.90%

Three-Class Softmax Probability Distribution

Class / Subtype	Full Medical Designation	Calculated Probability
CLL	Chronic Lymphocytic Leukemia / Small Lymphocytic Lymphoma	34.19%
FL	Follicular Lymphoma	2.90%
MCL	Mantle Cell Lymphoma	62.90%

Visual Explainability: Attention Heatmap (Grad-CAM++)



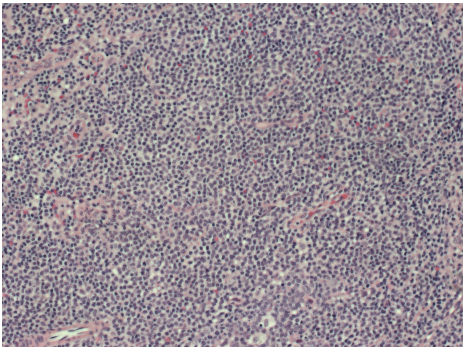

Original Histological Slide



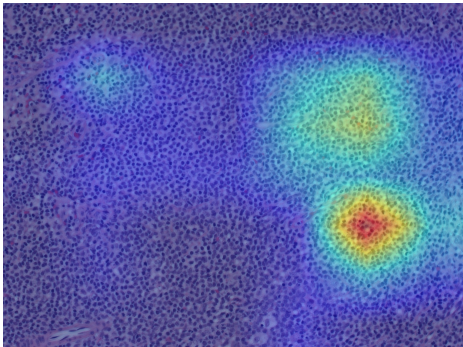

Grad-CAM++ Cellular Attention

Histopathological Morphology Summary

Monotonous expansion of mantle zone or diffuse pattern of small-to-medium lymphocytes with irregular, cleaved nuclear contours and hyalinized blood vessels.

ACADEMIC RESEARCH & CLINICAL DECISION SUPPORT NOTICE:

This automated report was produced by the 'Attention Augmented Residual Deep Learning Framework for Lymphoma Detection' as a research-grade computer-aided screening tool. This system does not constitute a definitive medical or pathological diagnosis. Rejection or 'No Lymphoma Detected' indicates that the image features fell below the model's high-confidence threshold and must not be interpreted as definitive proof of cancer-free tissue. All digital pathology findings must be correlated with clinical context, immunohistochemistry (CD5, CD10, CD20, Cyclin D1), and board-certified pathological review.