# Clinical Features of DR

Present by Kiwi

# Normal Retinal



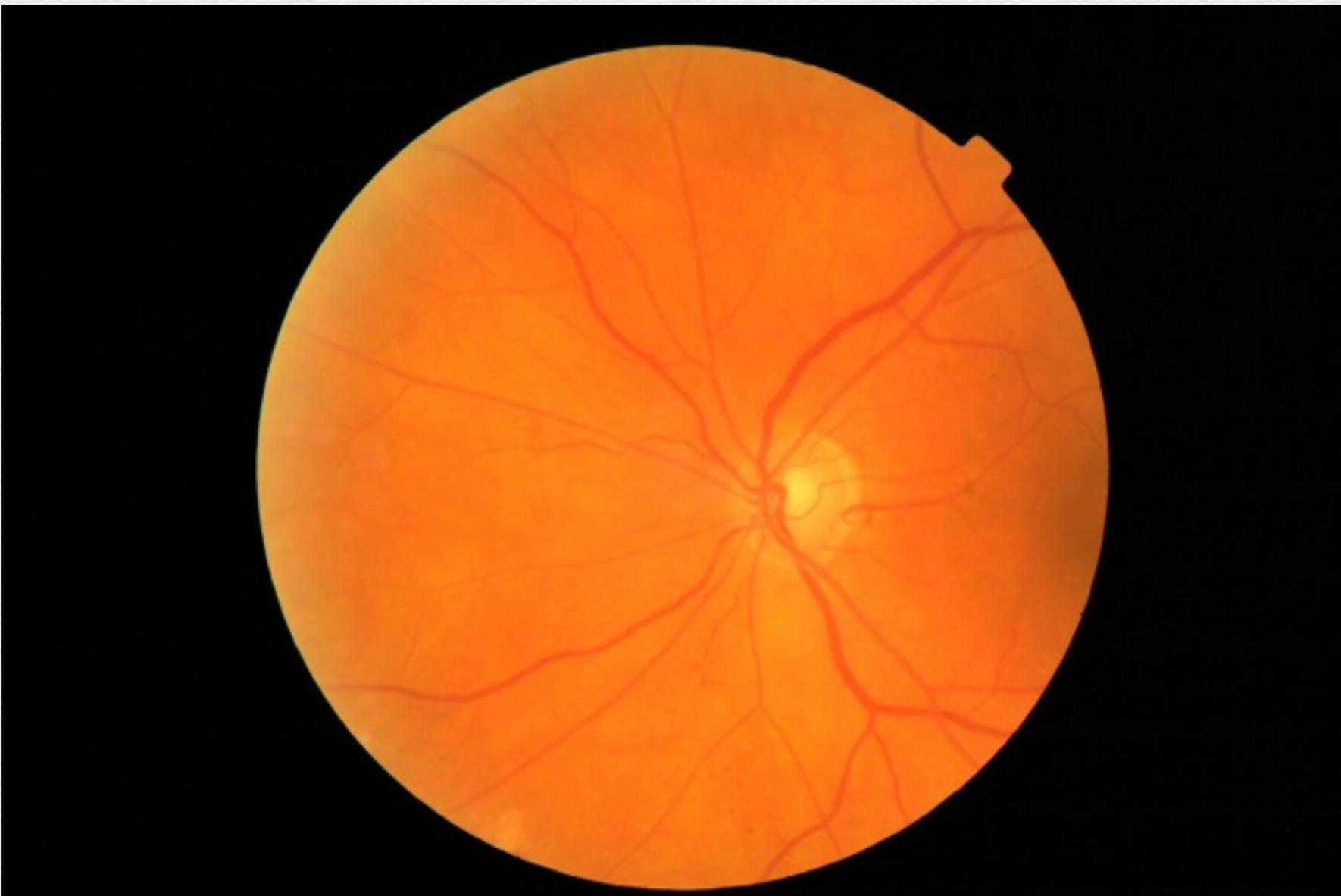

# Normal Retinal

macular

optic disc



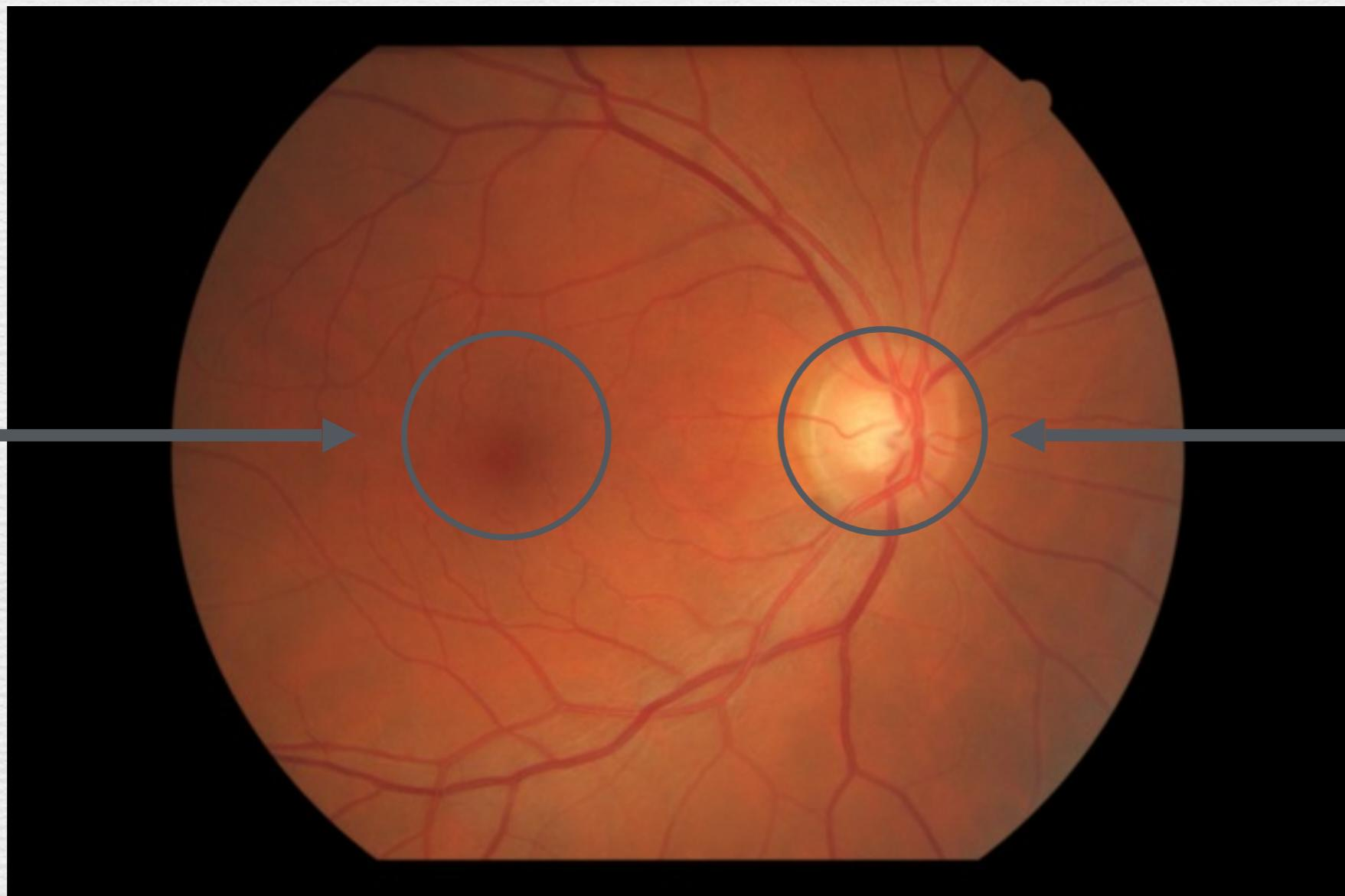

# Microaneurysms



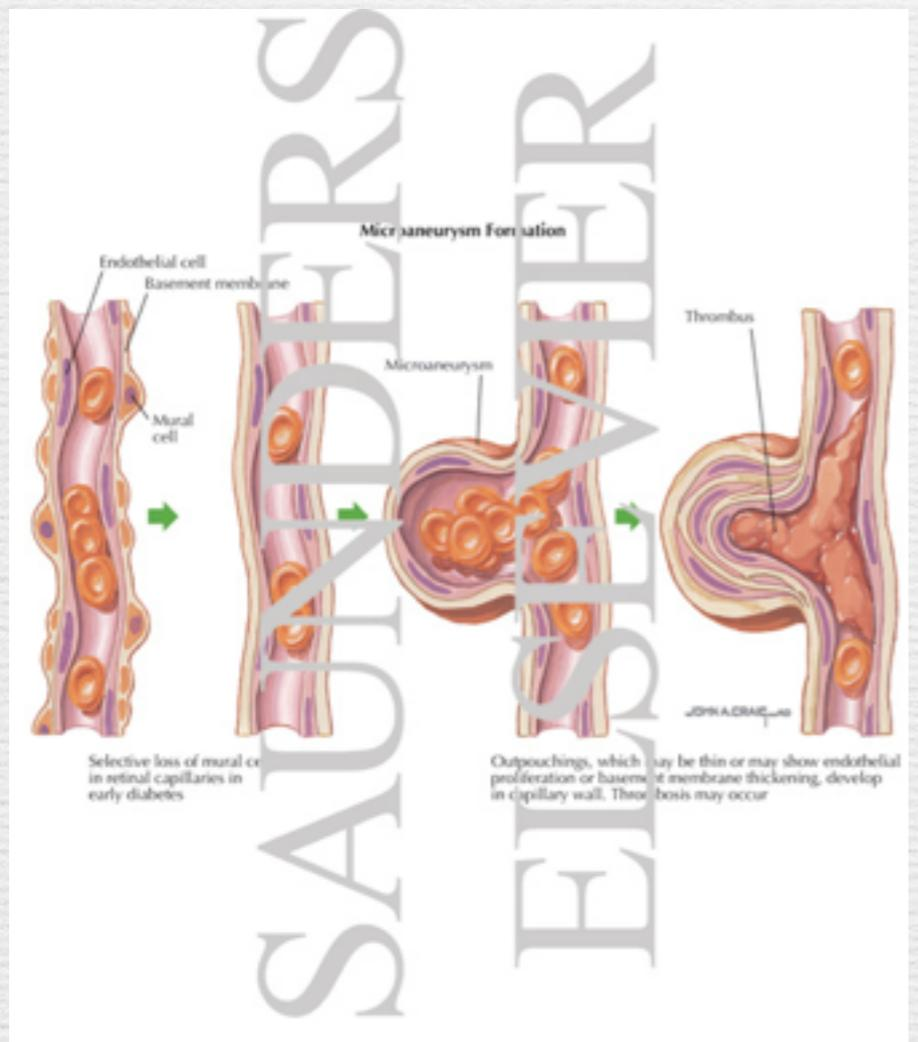

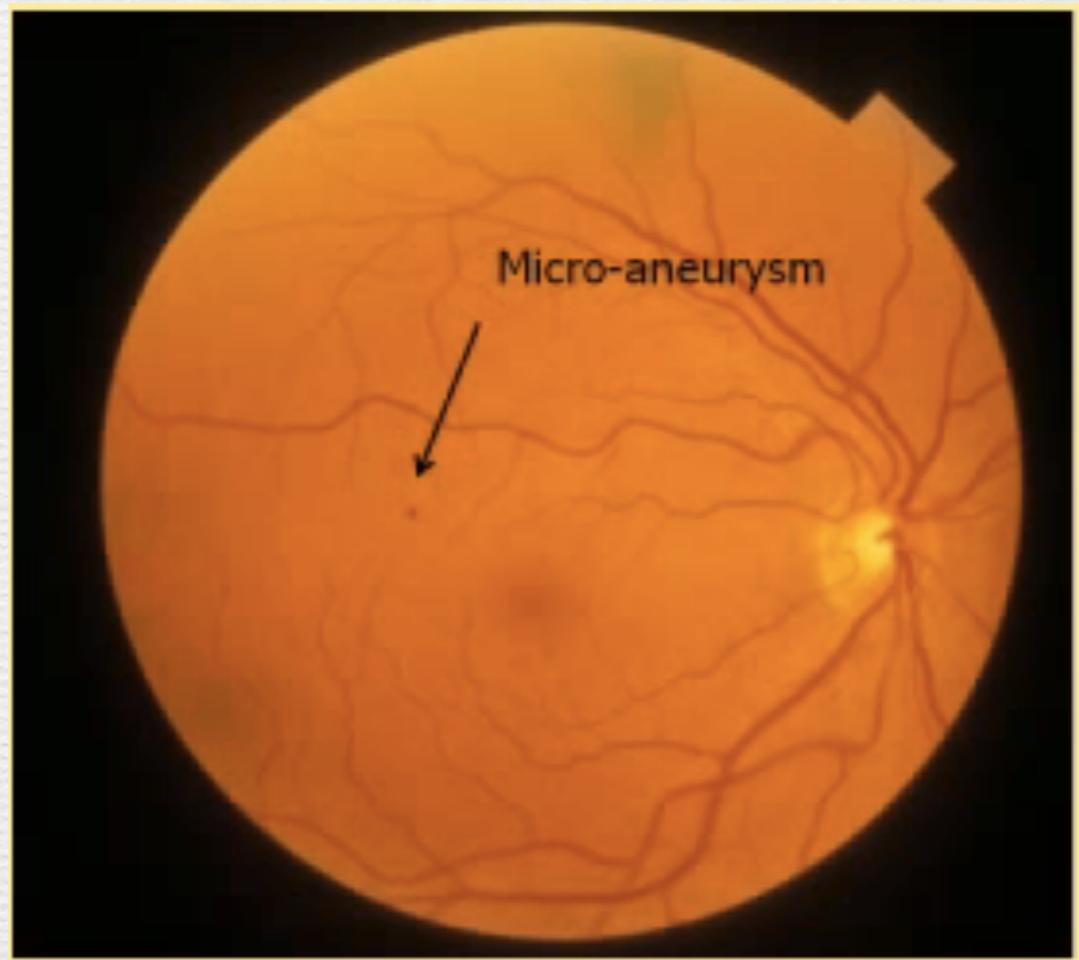

# Microaneurysms



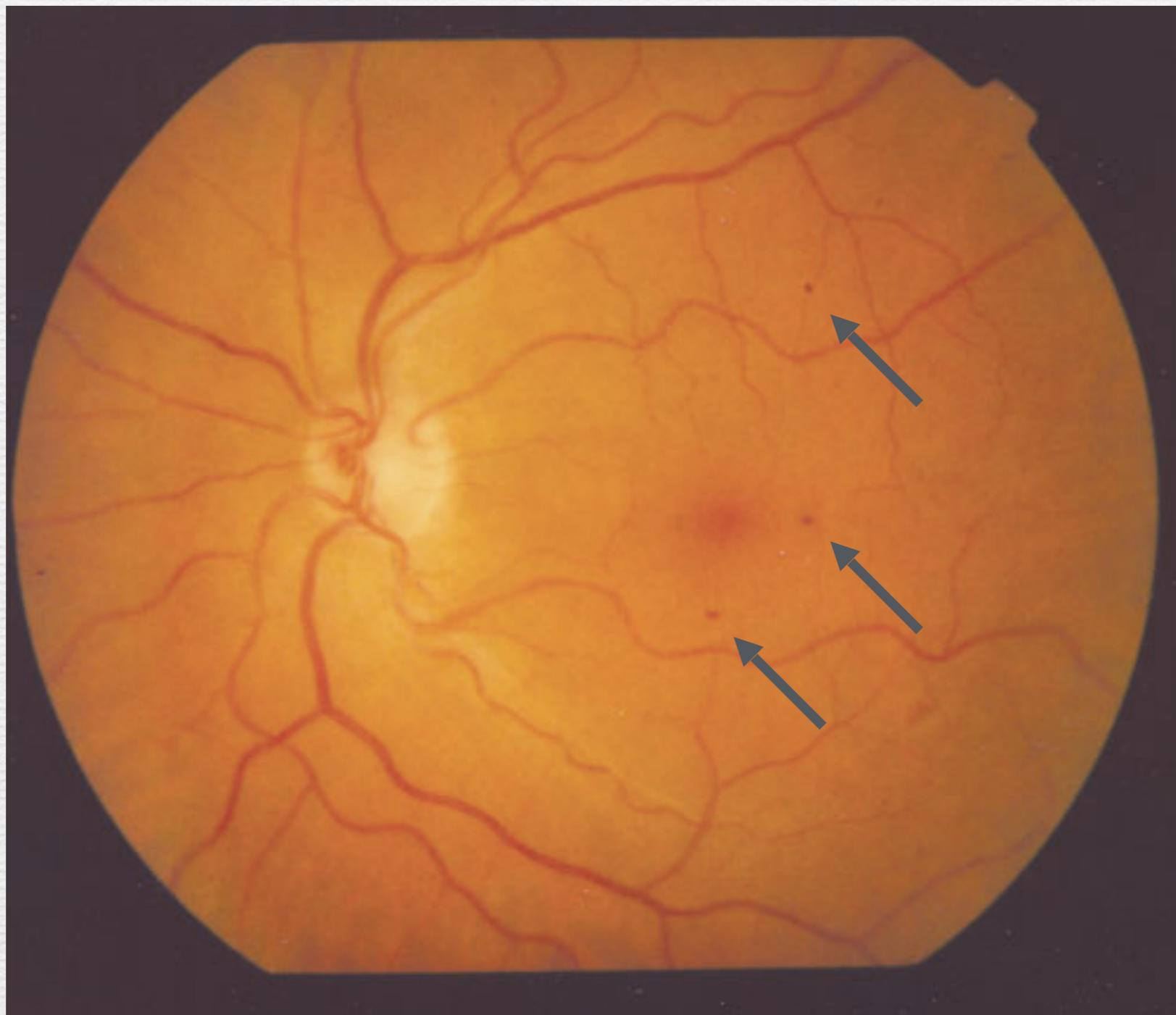

# Microaneurysms



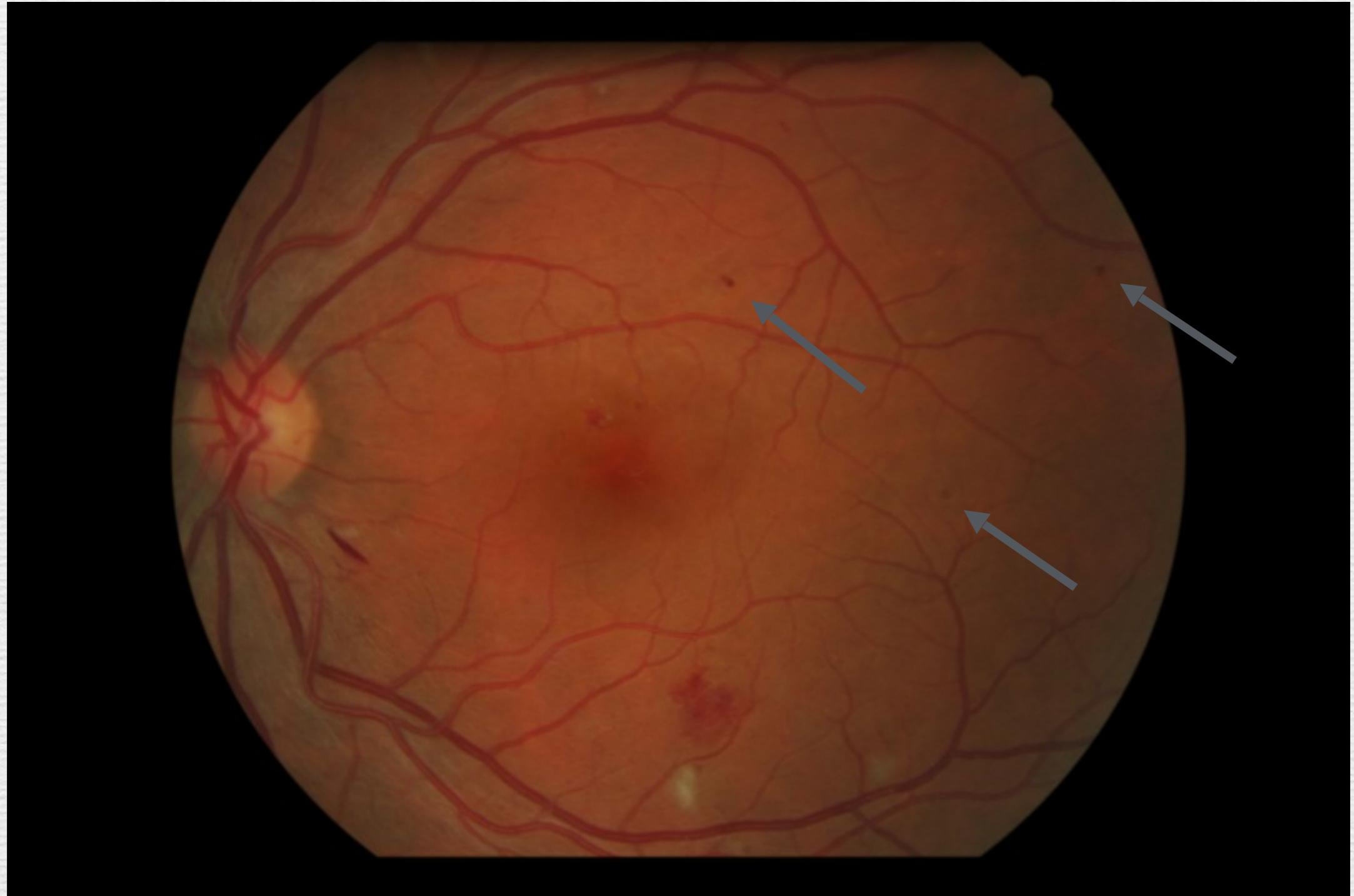

# Microaneurysms



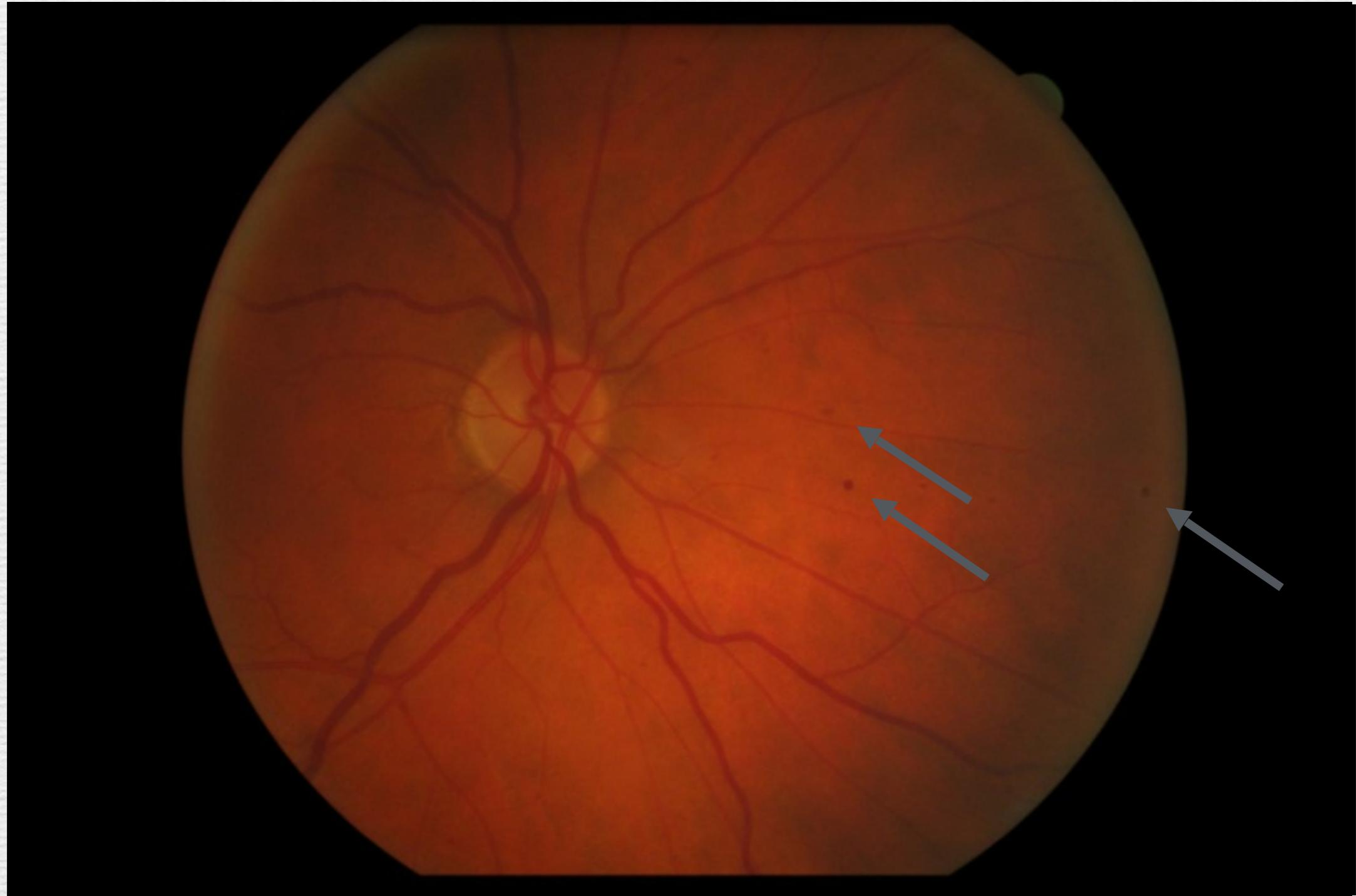

# Haemorrhages



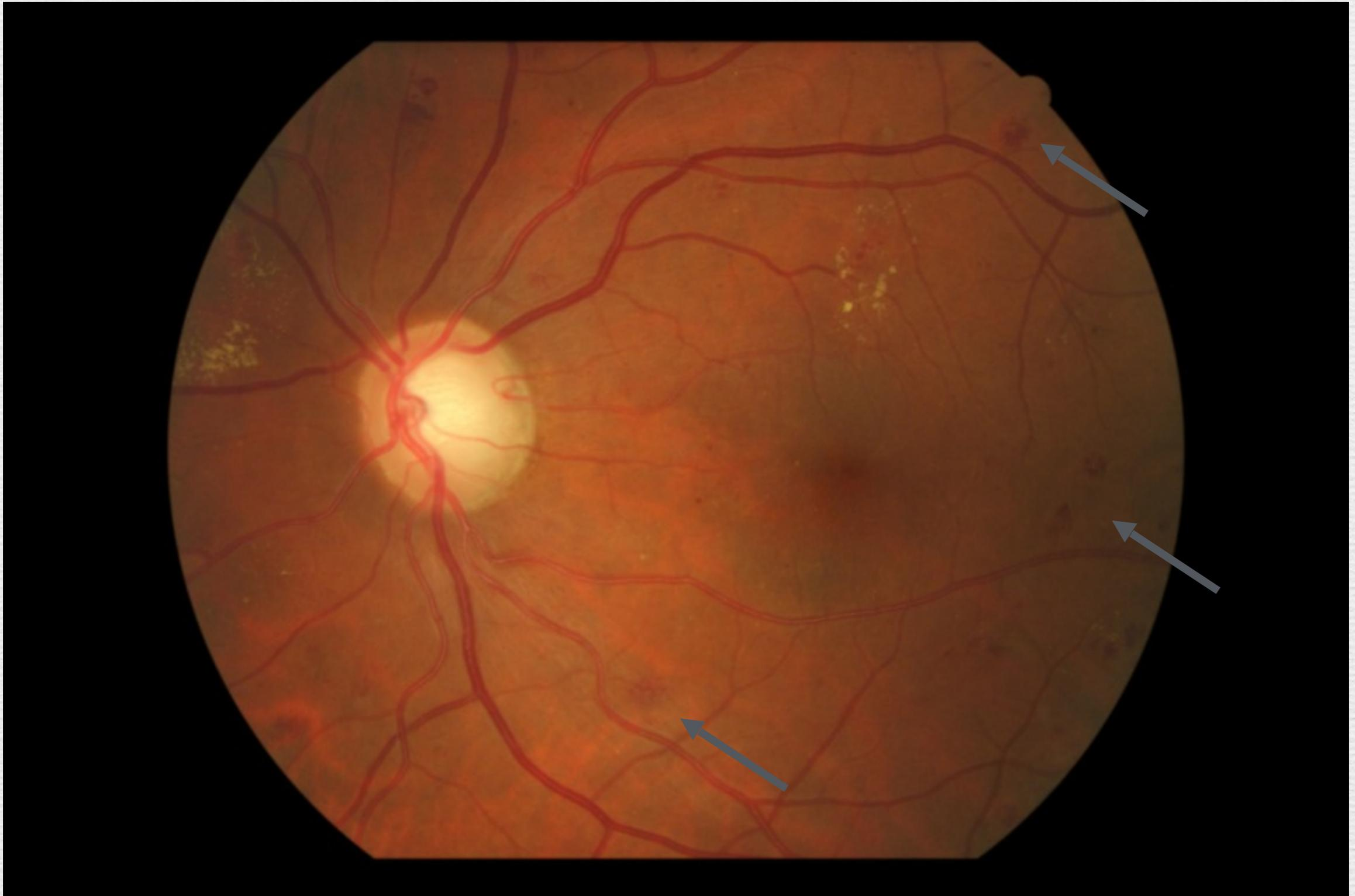

# Haemorrhages



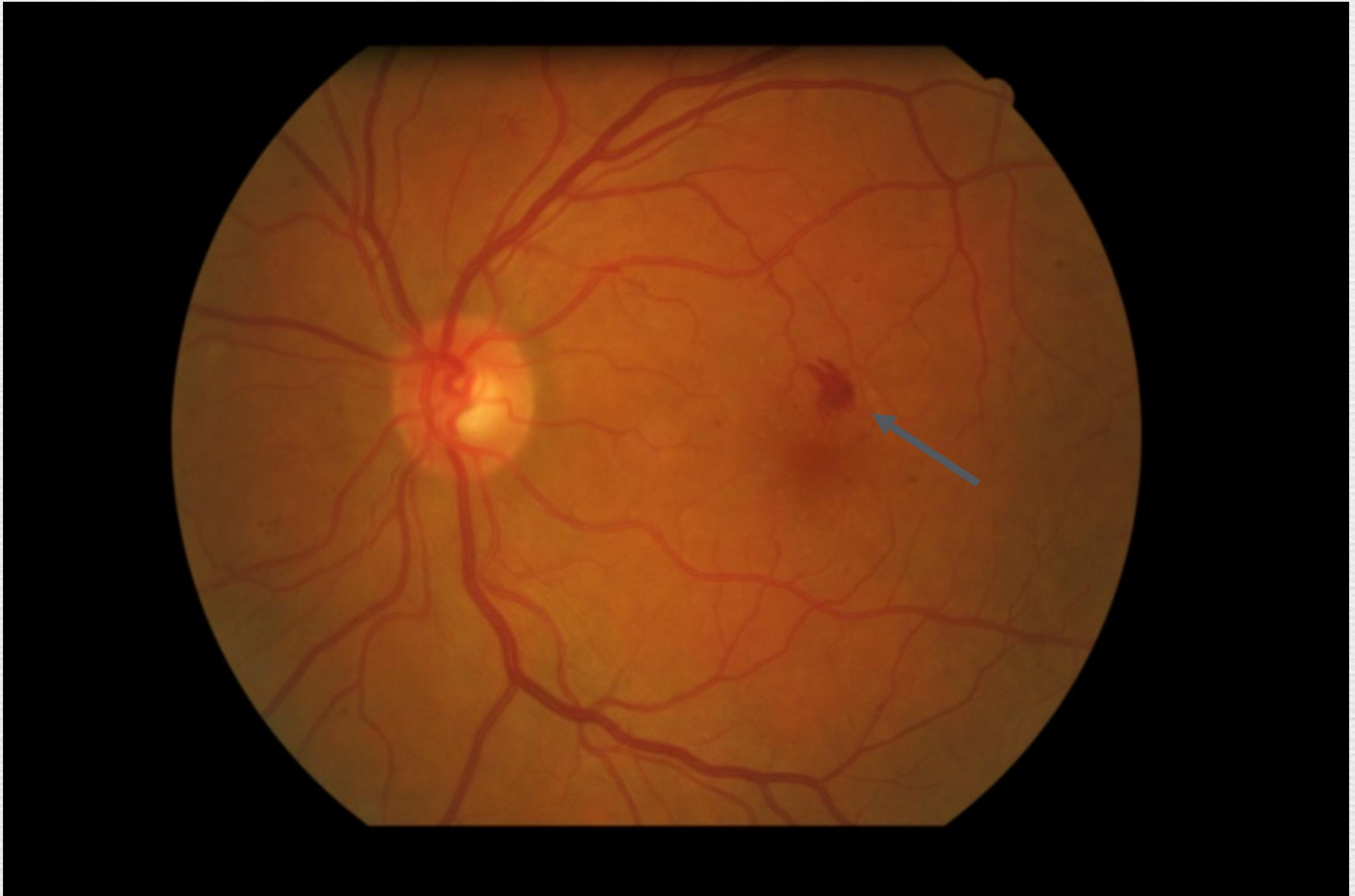

# Haemorrhages



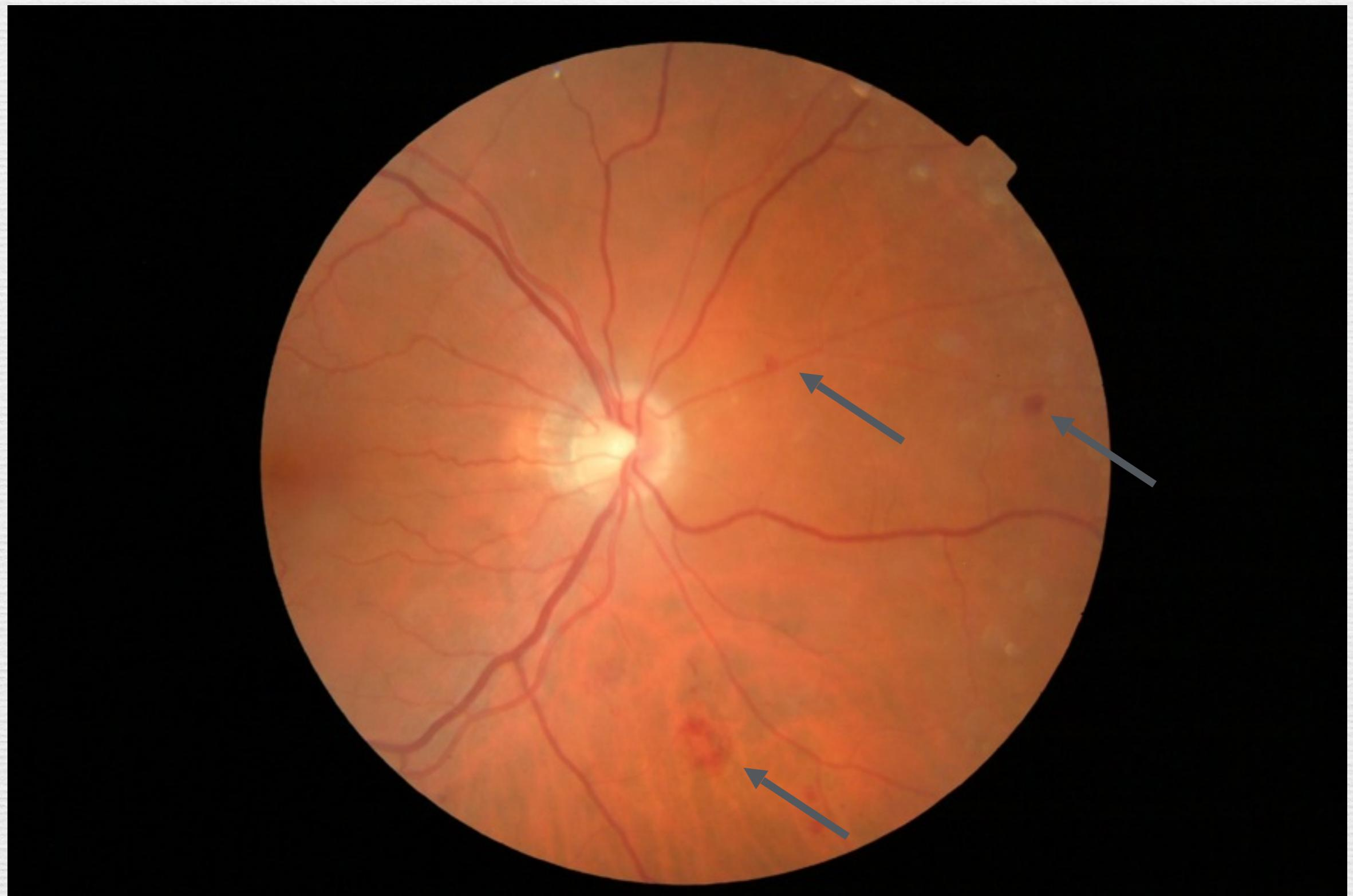

# Flame-Haemorrhages



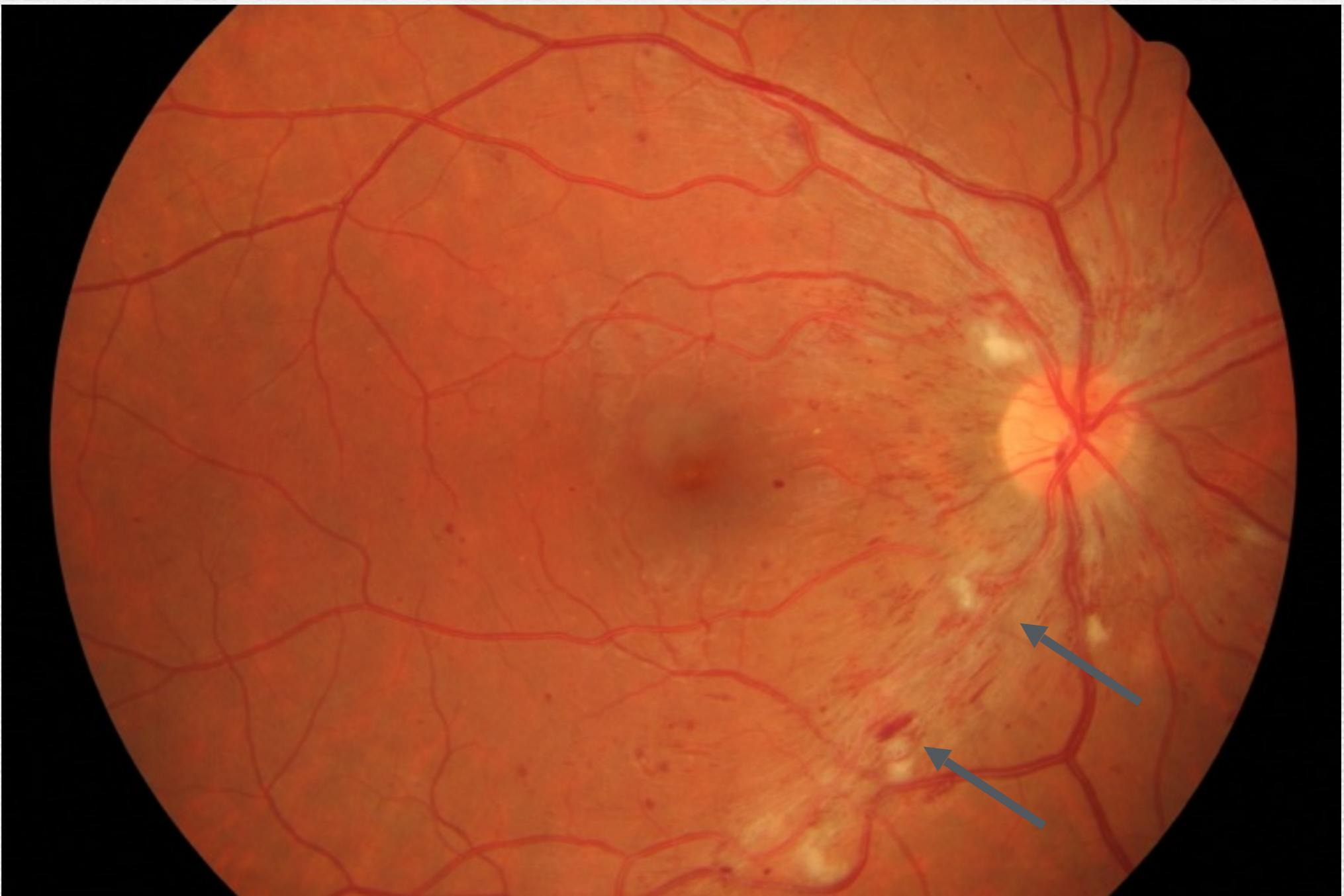

# Exudates (Hard Exudate)



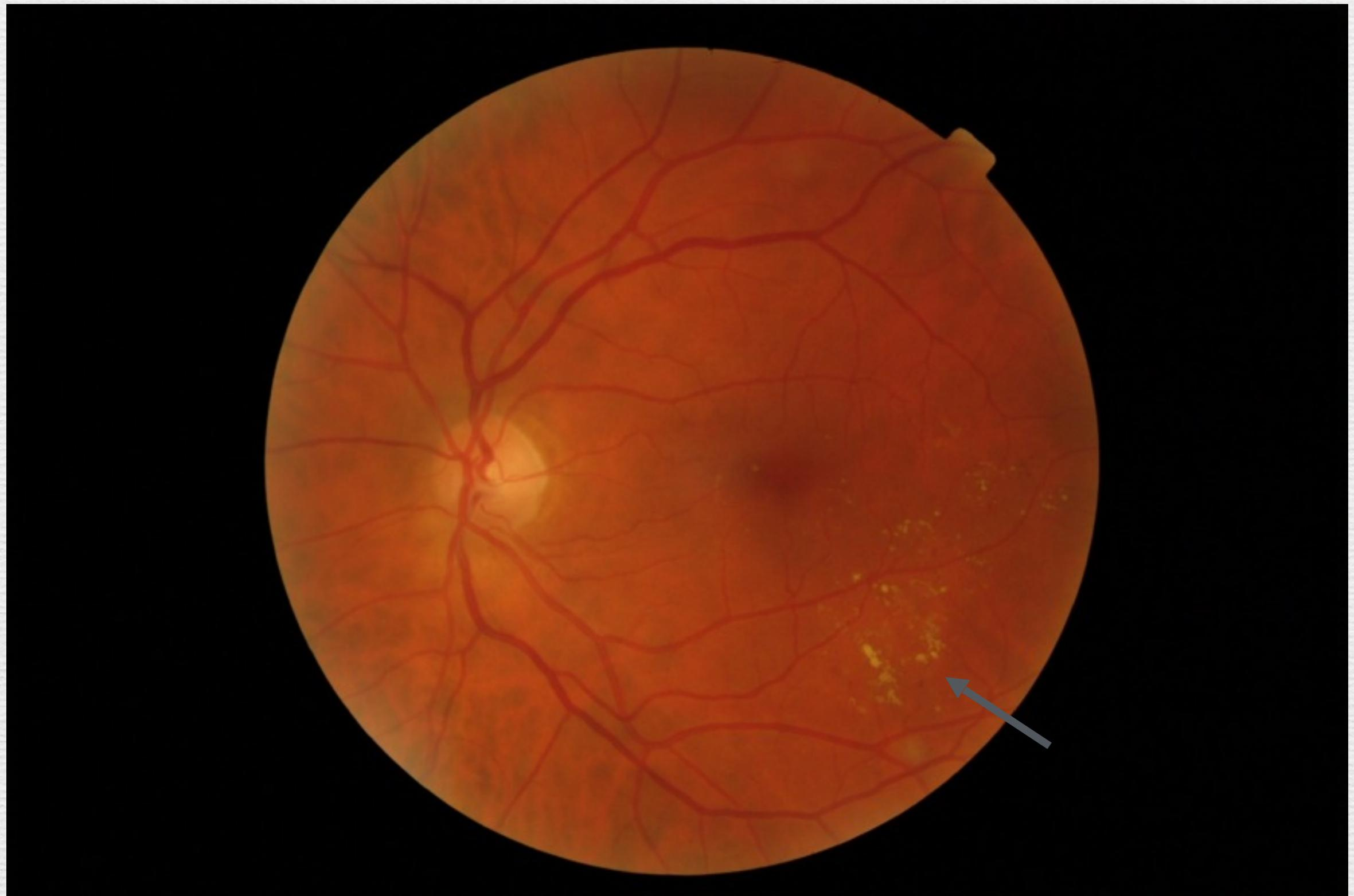

# Exudates (Hard Exudate)



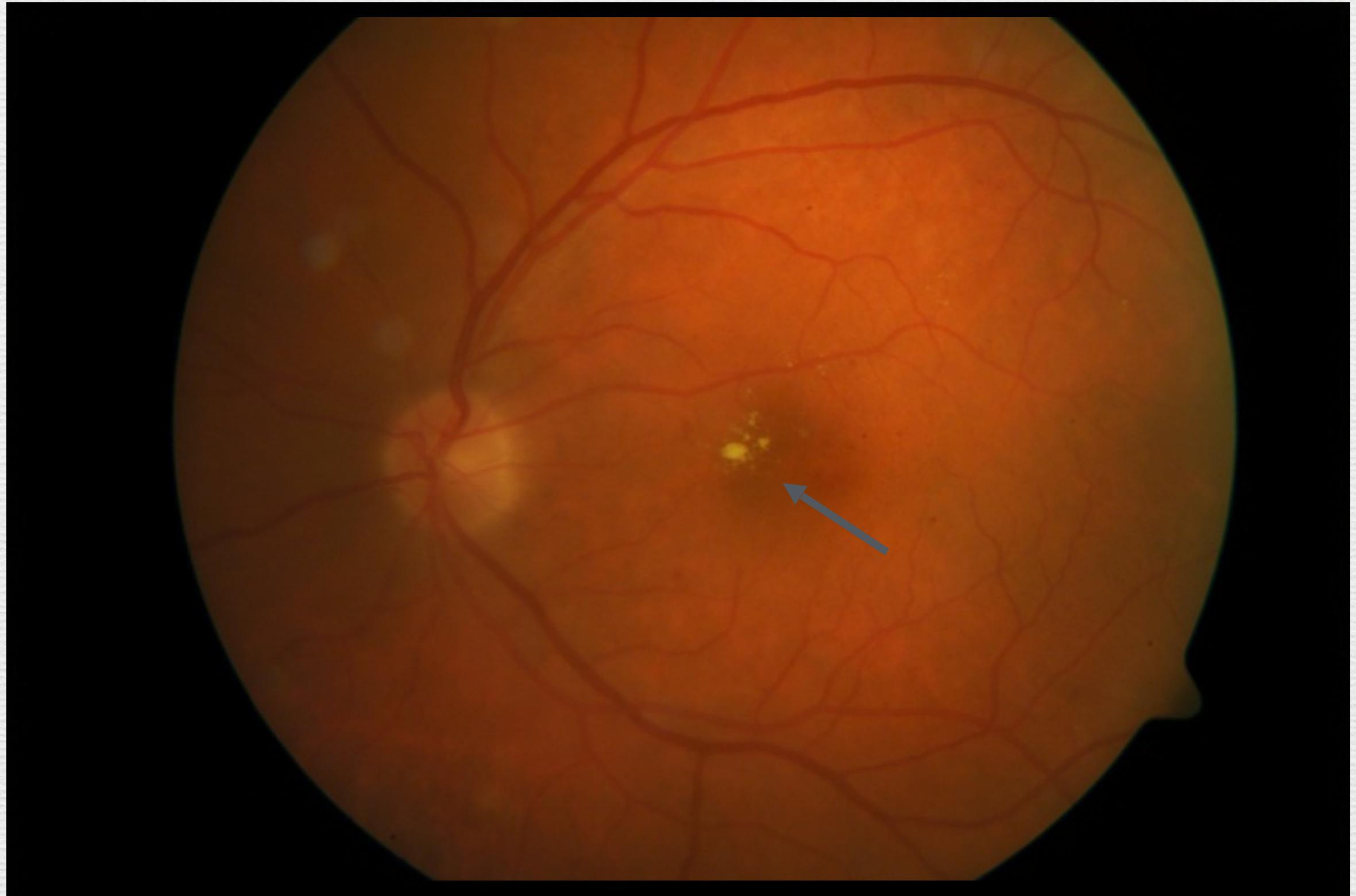

# Exudates (Hard Exudate)



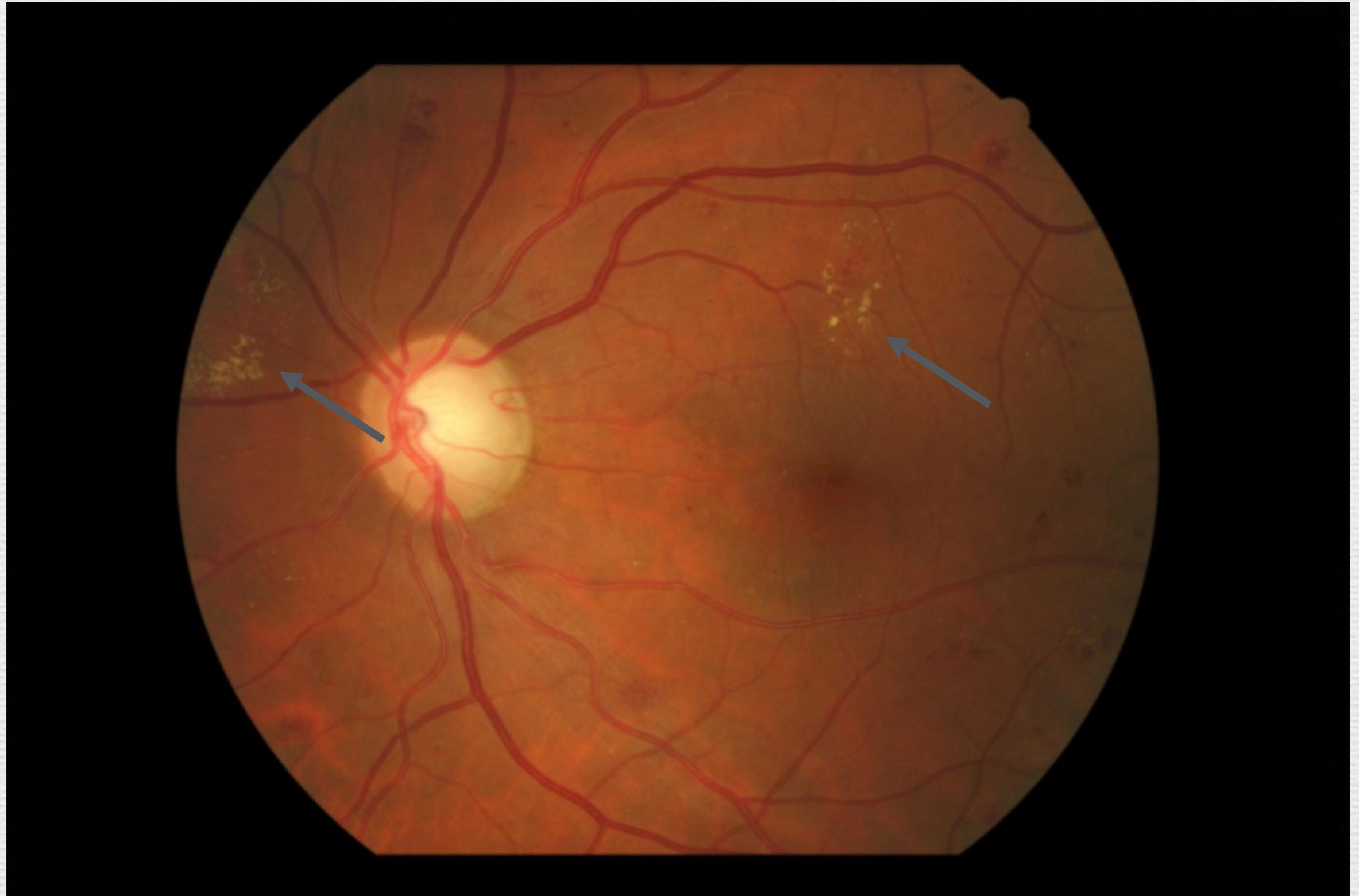

# Exudates (Soft Exudate\Cotton wool spot)



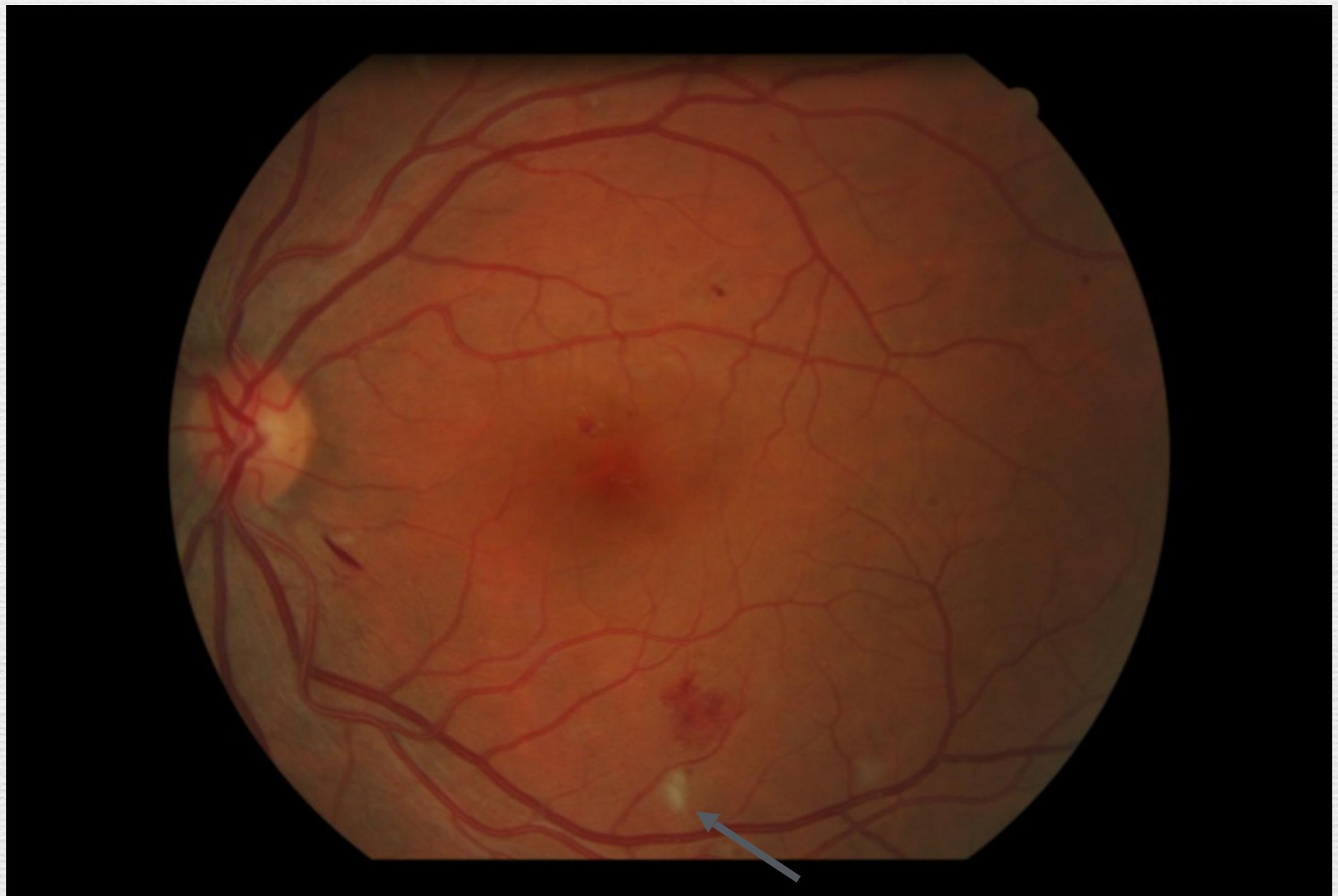

# Exudates (Soft Exudate\Cotton wool spot)



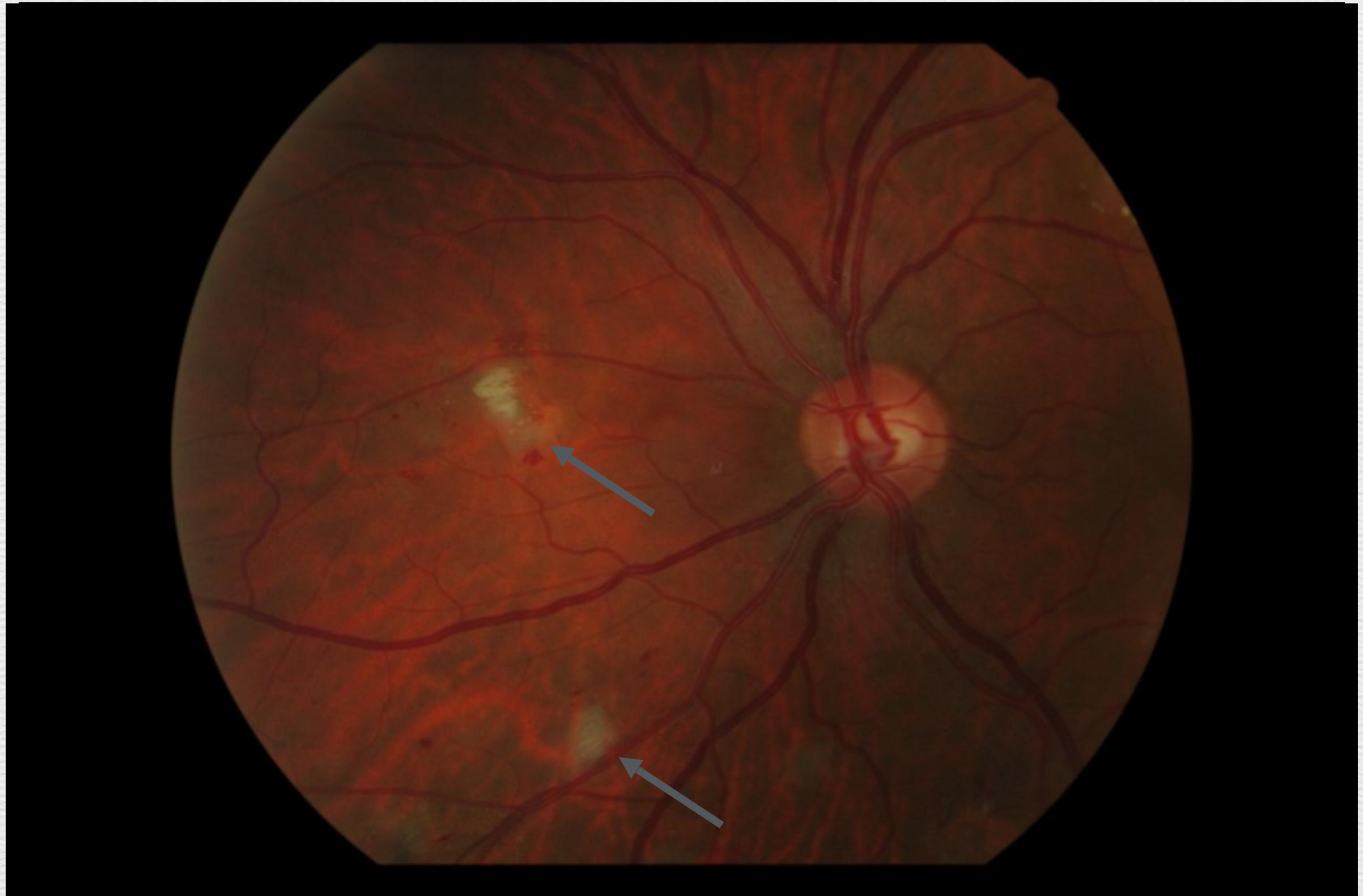

# Exudates (Soft Exudate\Cotton wool spot)



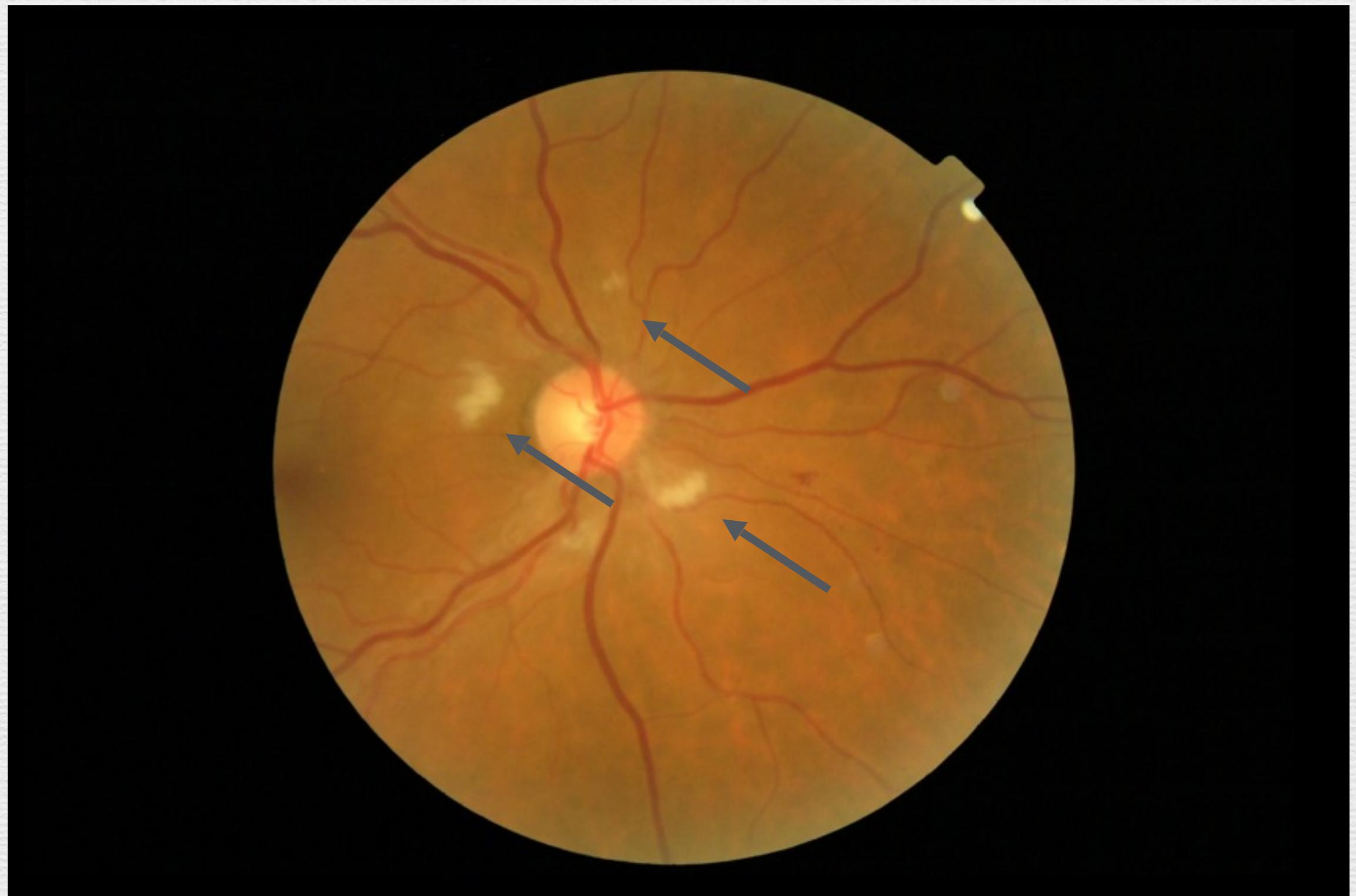

# Venous Beading



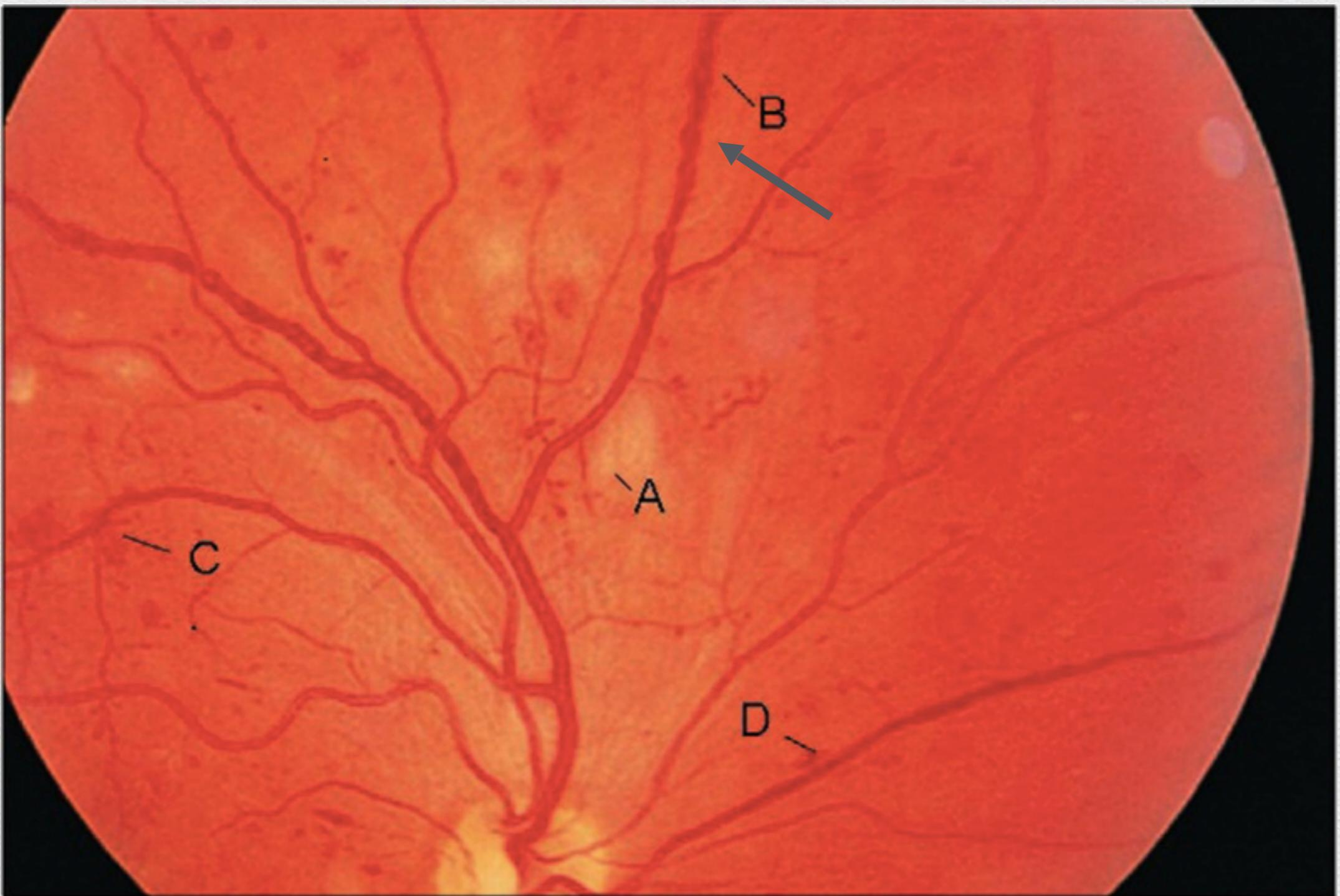

# Venous Beading



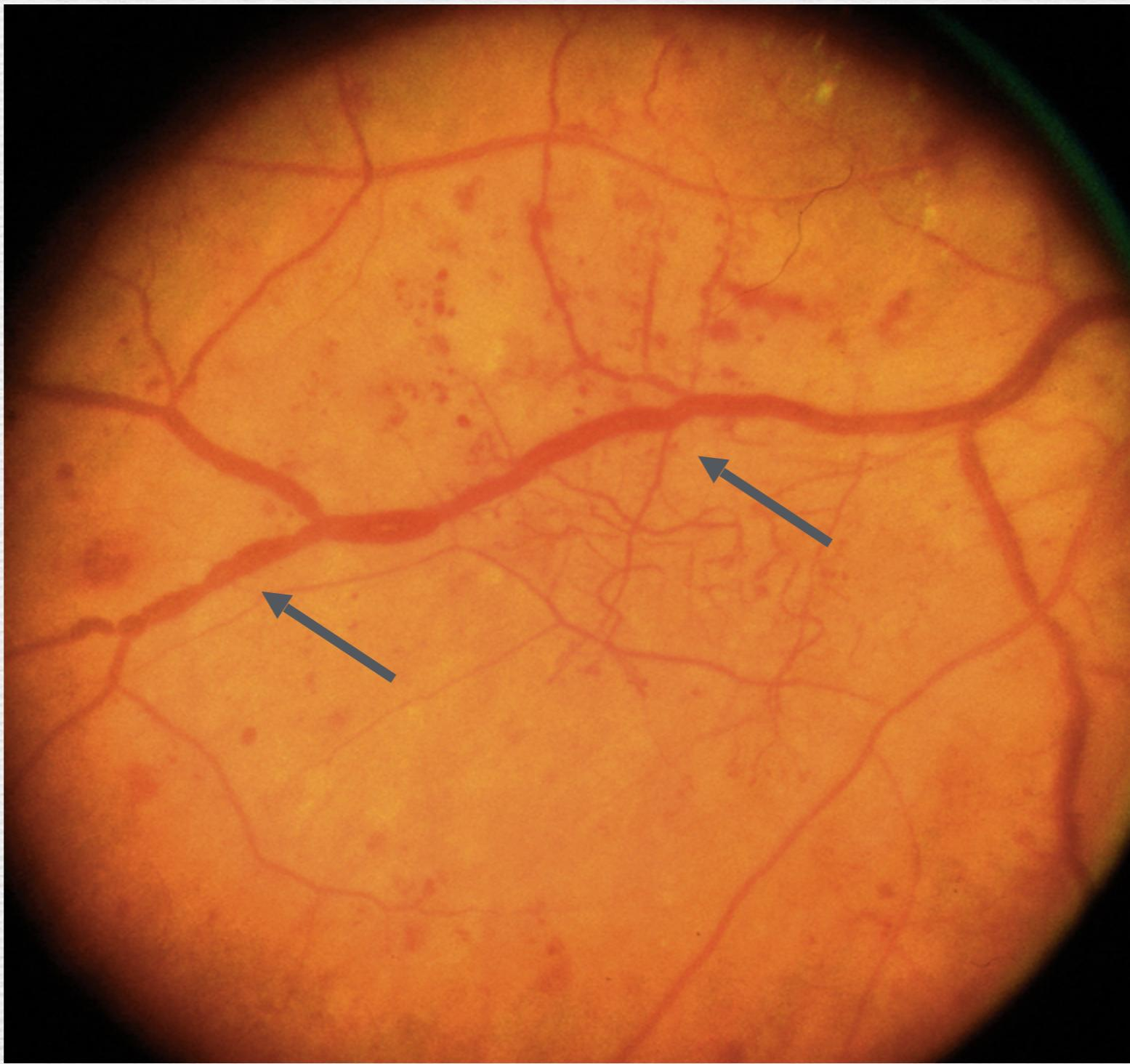

# Proliferative DR



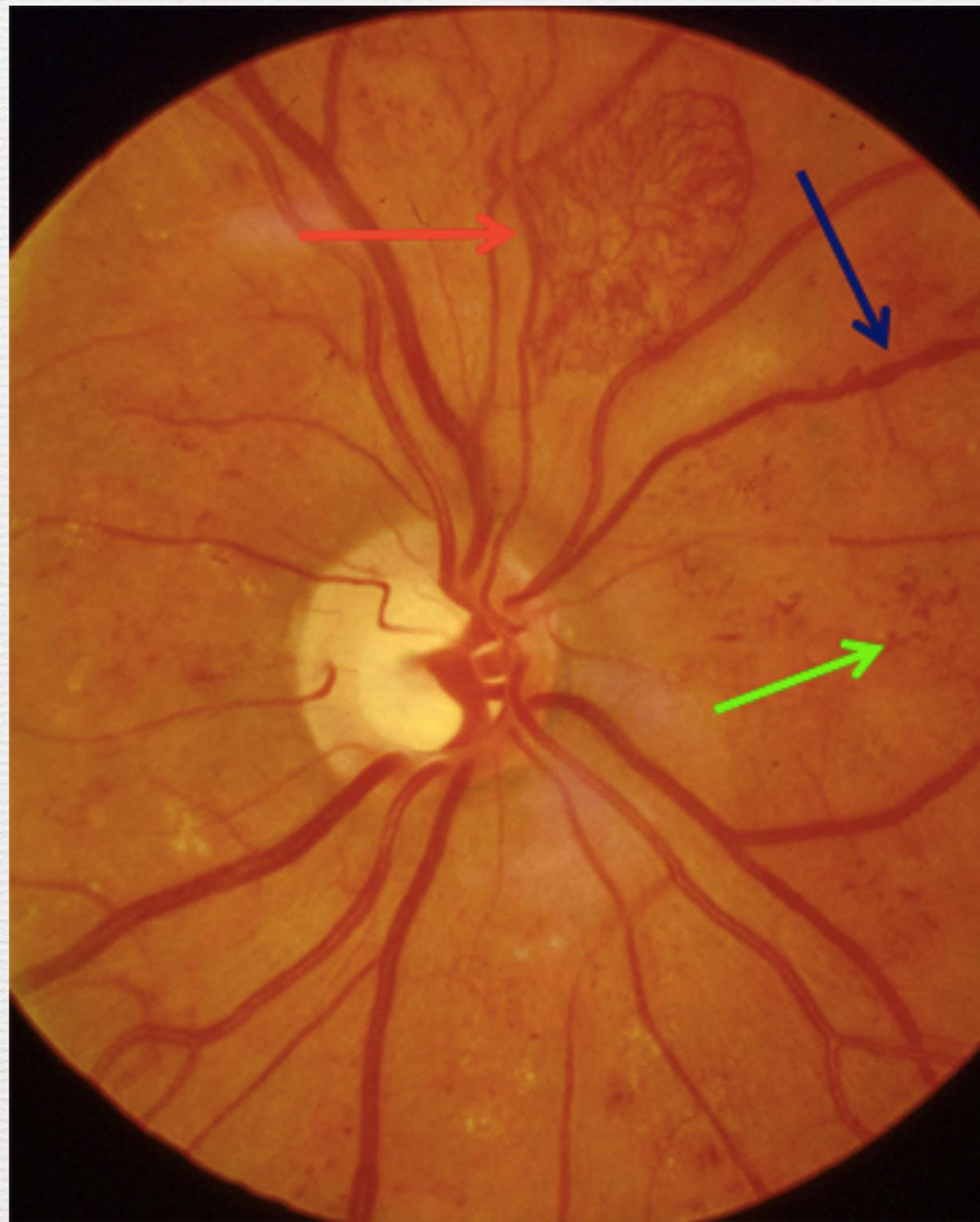

# Proliferative DR



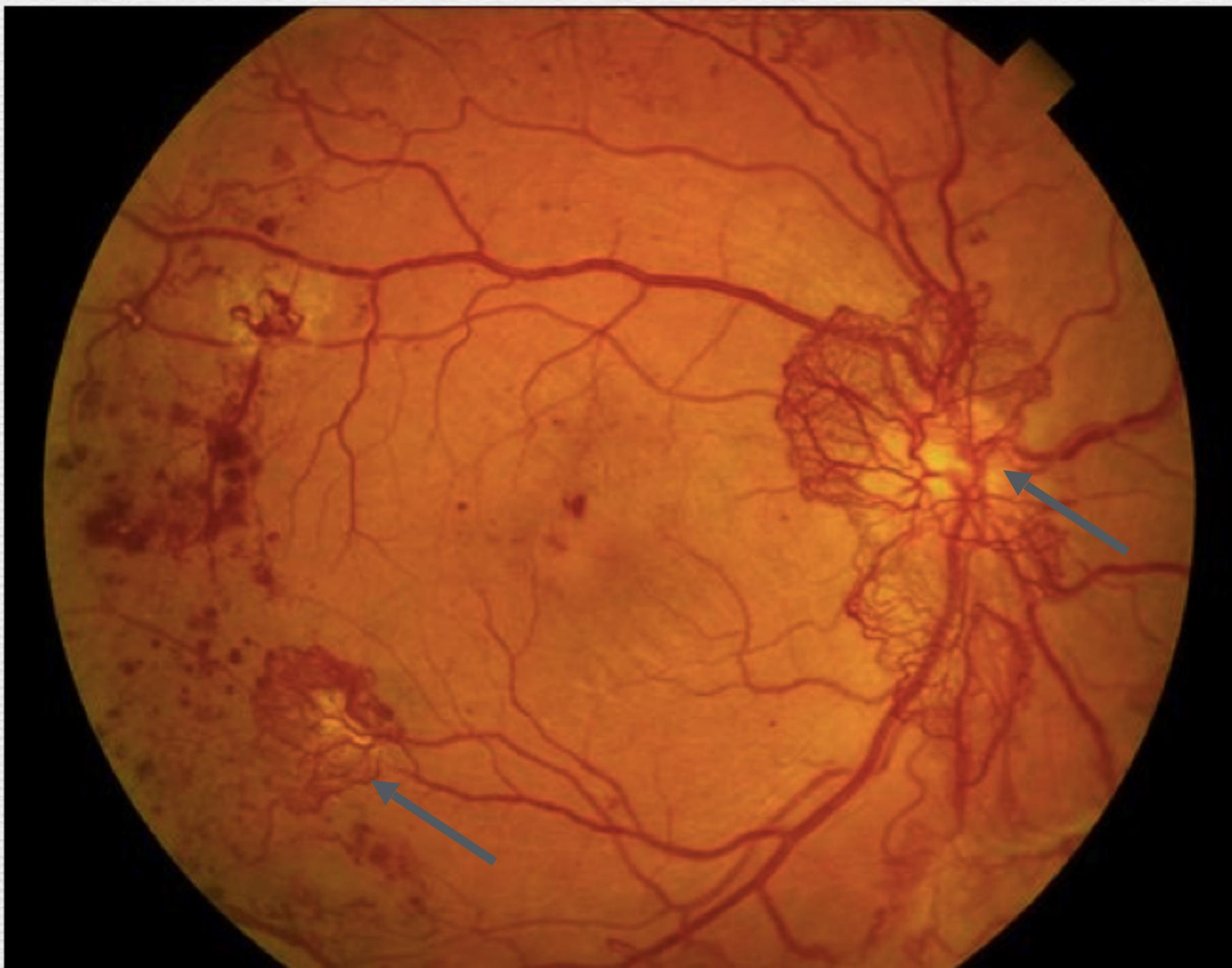

# Laser Treatment



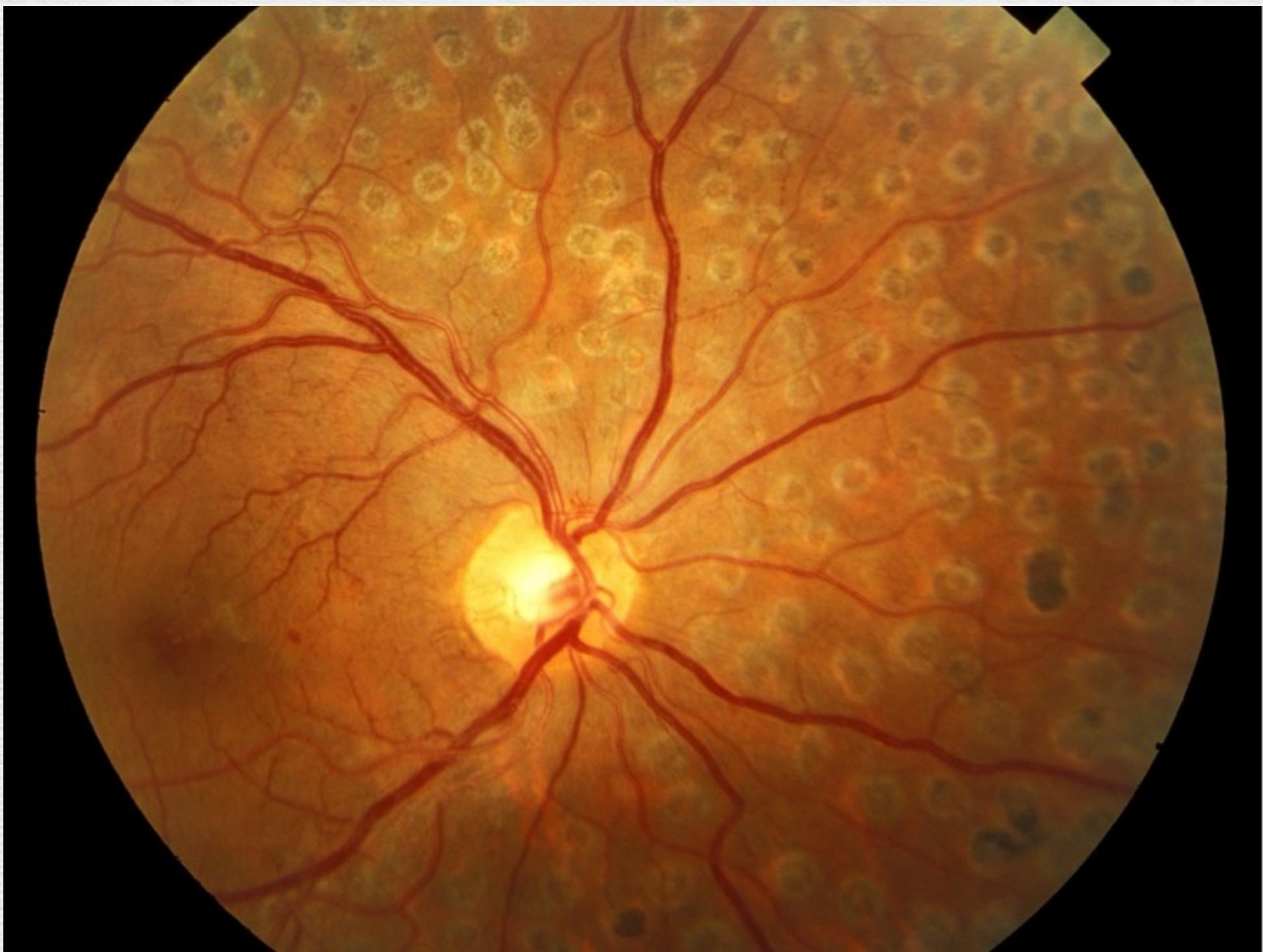

# Summary

