

# Longitudinal evidence map for the mature-colonocyte score



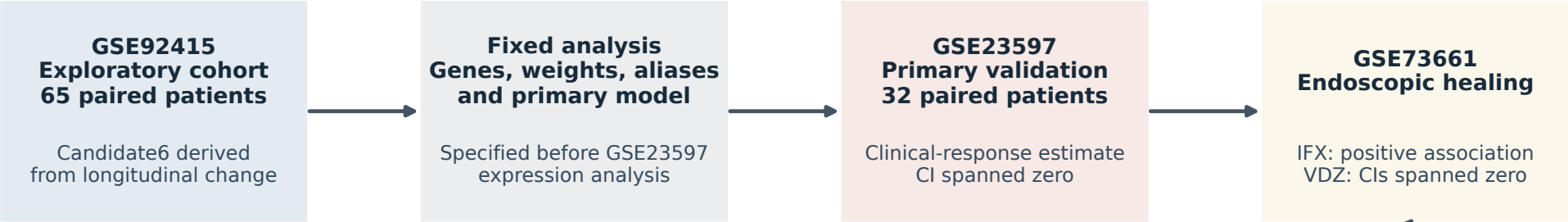

## Study finding

Candidate6 marks mature epithelial recovery. The clearest signals were endoscopic healing and CT-colonocyte state recovery.

