2.BONE RECESSION AFTER SUBSEQUENTLY LOSS OF TEETH





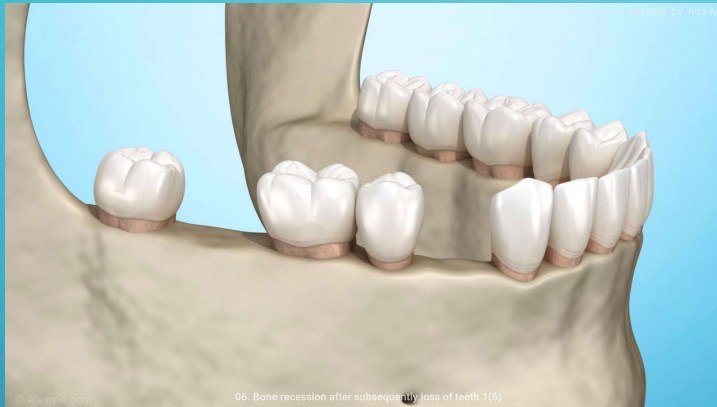

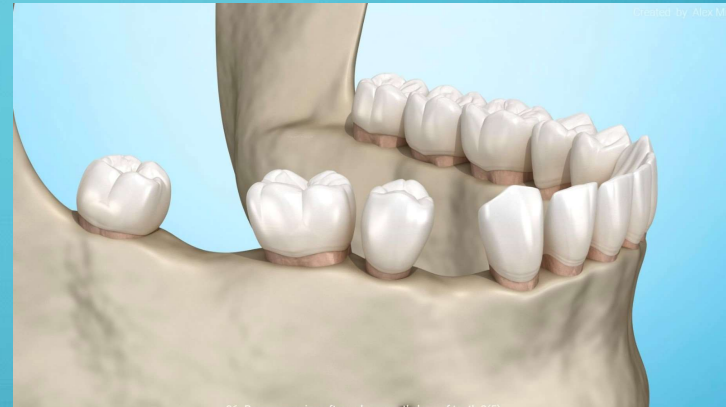

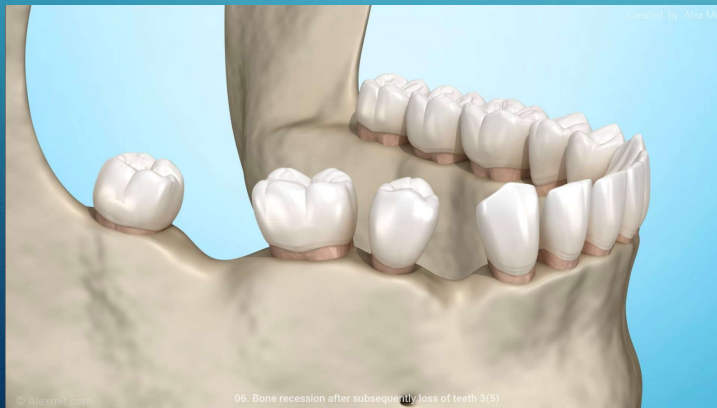

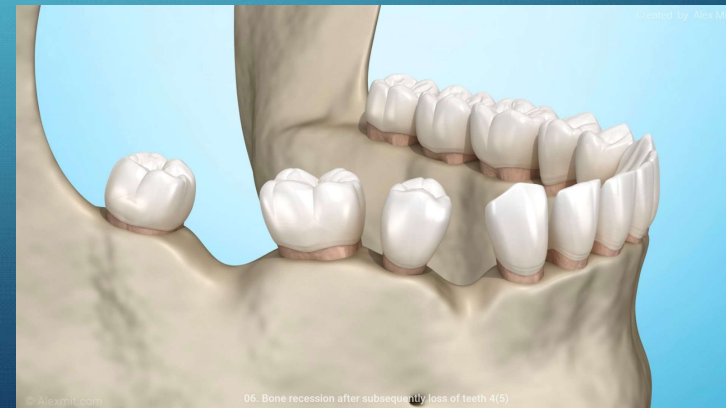

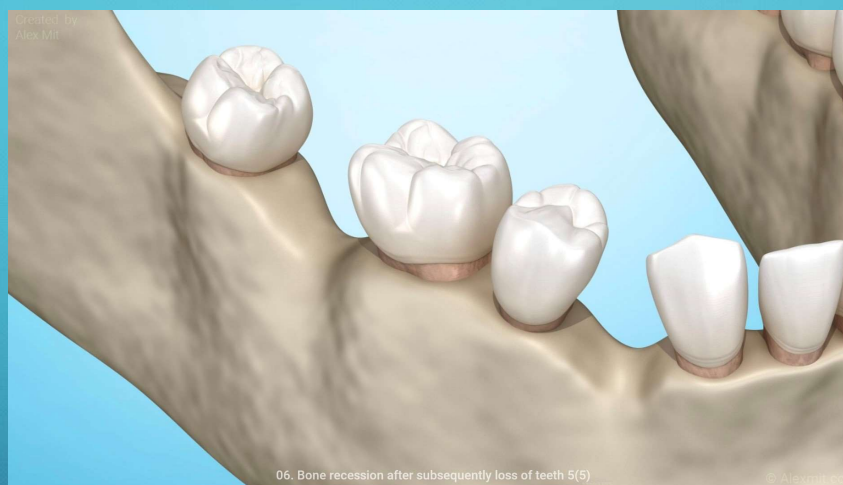

06. Bone recession after subsequently loss of teeth 5(5)