PATIENT NAME
Peter Parker

AGE
20

SEX
Male

REF. BY
Dr. Stephen Strange



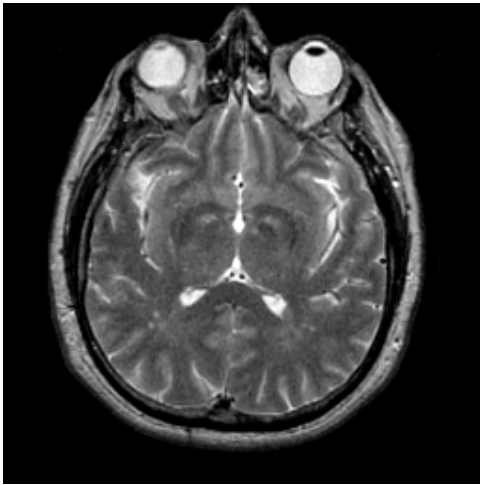

CLINICAL QUESTION

What is the modality in this image?

MODEL ANSWER

mr - t2 weighted

DOCTOR NOTES

The model's answer is correct

Date: _____

AUTHORISED SIGNATURE & STAMP