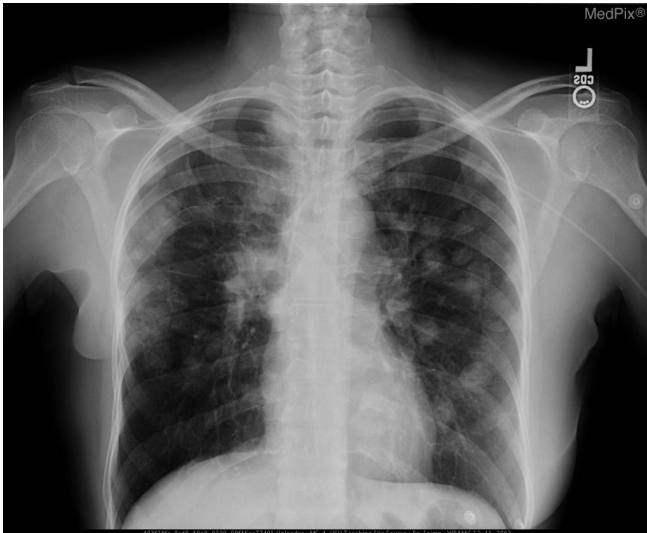




CLINICAL QUESTION

What is the anomaly that is visible in this scan?

MODEL ANSWER

pulmonary nodules

CLINICIAN NOTES

france -1.5