

# ECG Signals

Normal

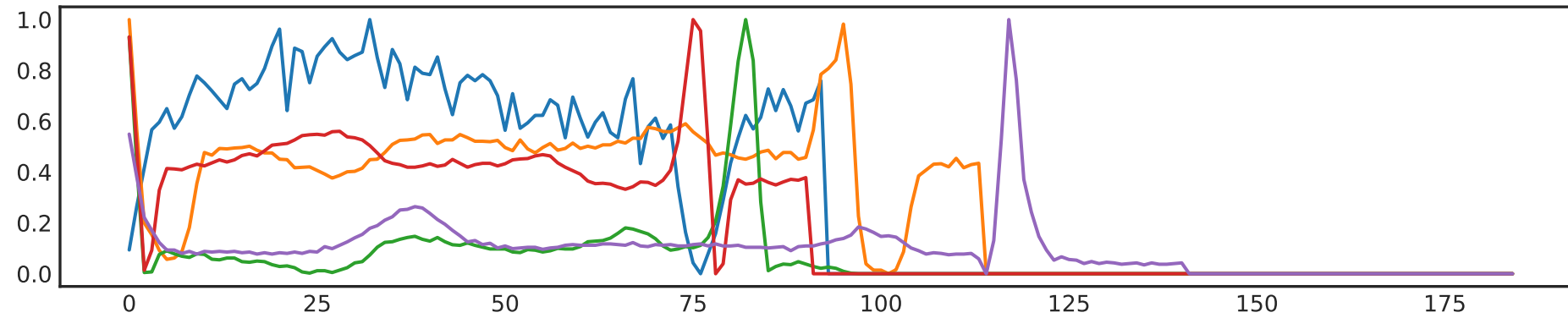

Artial Premature

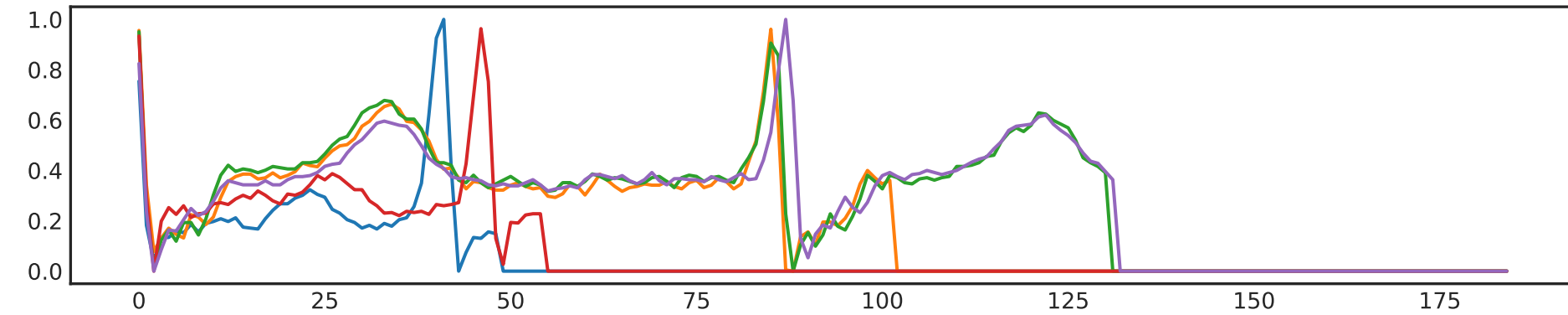

Premature ventricular contraction

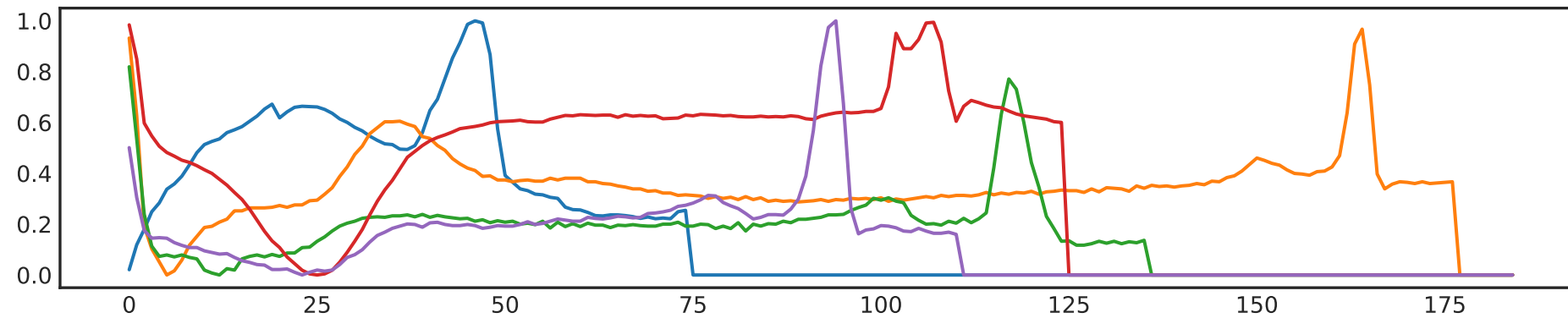

Fusion of ventricular and normal

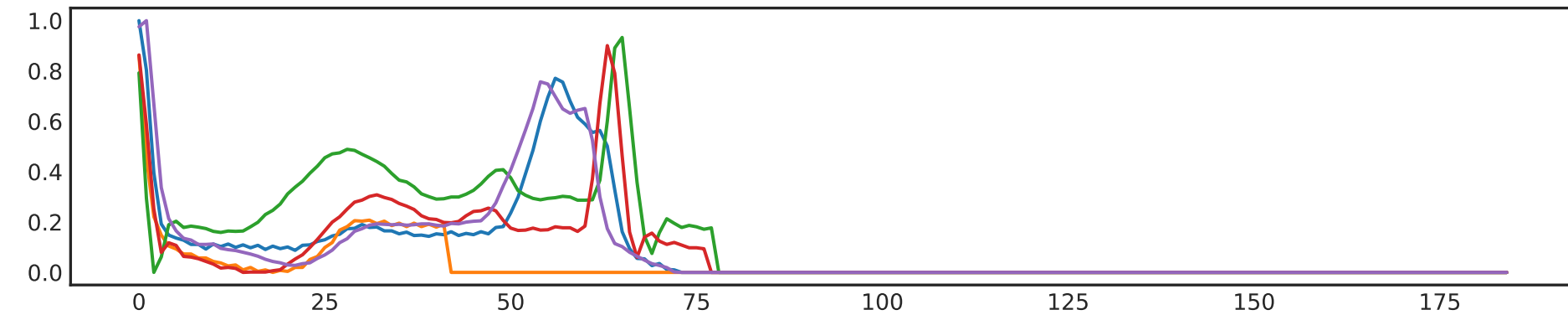

Fusion of paced and normal

