DIABETIC RETINOPATHY DIAGNOSTIC REPORT

Automated IVP & Deep Learning Clinical Advisory System

Patient Name: Maadhav Agarwal

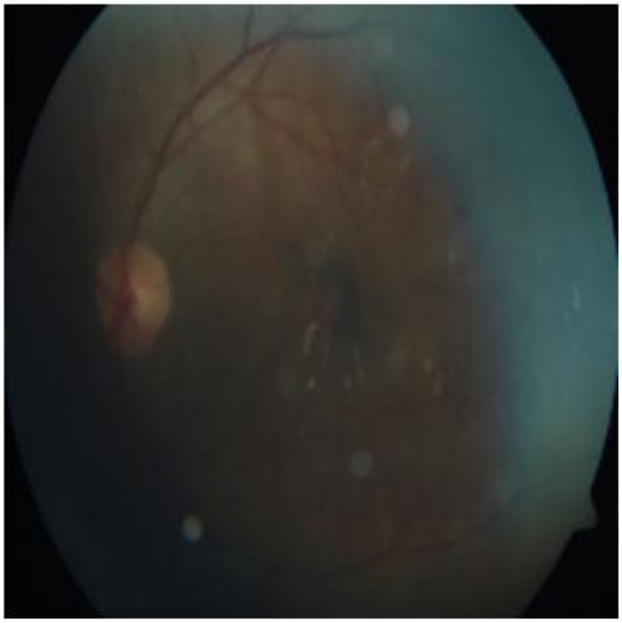
Scan Date: 2026-08-27

Age / Sex: 52 / Male

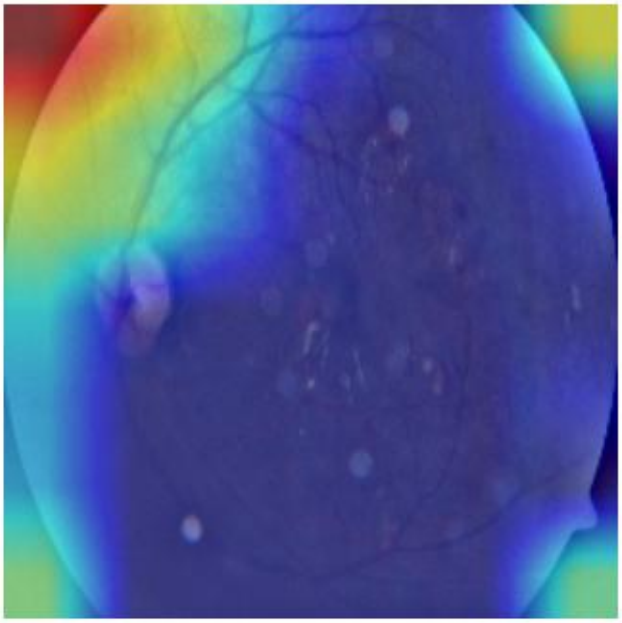
Examined Eye: Right Eye (OD)

DIAGNOSIS: Grade 1: Mild Non-Proliferative DR (NPDR)

Confidence: 69.1%



Raw Retinal Fundus Scan



Grad-CAM Lesion Heatmap

CLINICAL RECOMMENDATIONS & TREATMENT PLAN

- Follow-up Schedule: Follow-up screening within 6 to 12 months.
- Glycemic & Systemic Target: Strict HbA1c target < 7.0%, aggressive blood pressure control (< 130/80 mmHg).

Key Clinical Actions:

- Schedule follow-up dilated fundus evaluation within 6–12 months.
- Review diabetic management plan with endocrinologist or primary care physician.
- Monitor lipid levels (statins as indicated by PCP).
- Patient counseling regarding early signs of visual changes (floaters, blurriness).

Medication / Laser Guidance: No intraocular injections or laser therapy indicated at this stage.