# DRISHTISETU | Offline Explainable AI Retinal Screening Report

## Case ID: DS-20260922-2768 | Patient Pseudo-ID: P-1006 | Eye: OS | Date: 2026-09-22 03:03:12

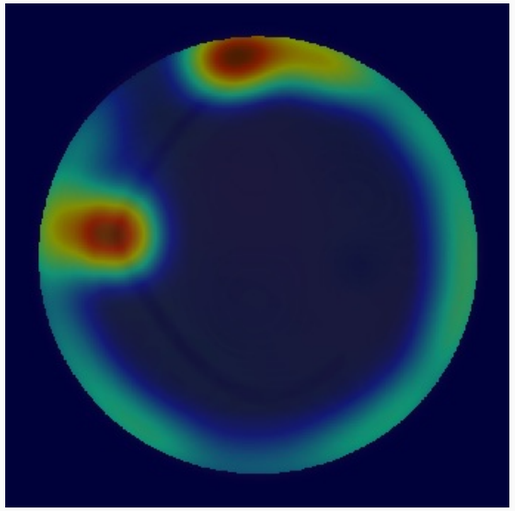
1. Original Fundus



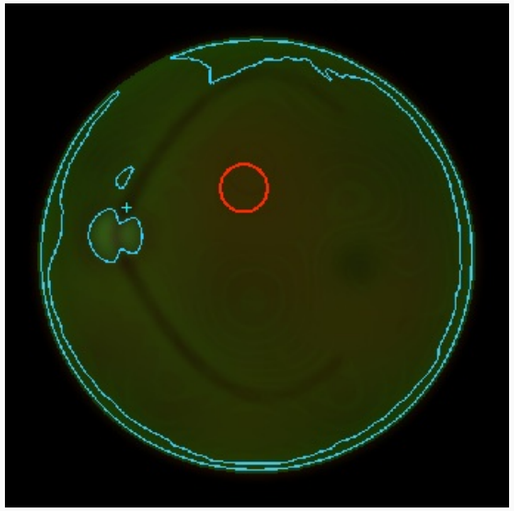
2. Preprocessed / Enhanced



3. Grad-CAM Attention



4. Lesion & Anatomy Map



**[IMAGE QUALITY]**
**Status: BORDERLINE (Score: 85/100)**

**[AI PREDICTION]**
**Severity: Moderate NPDR (Level 2)**
**Referable DR: true**
**Calibrated Risk: 72.3%**
**Confidence: 35.8%**

[LESION EVIDENCE]
Microaneurysms: 0
Haemorrhages: 0
Hard Exudates: 0
Soft Exudates: 3

[VASCULAR BIOMARKERS]
Vessel Density: 17.2%

**[SAFETY GATING]**
**Status: HUMAN_REVIEW_REQUIRED**
**Uncertainty: 75.1%**
**OOD Flag: false**
**Human Review: true**

**[CLINICAL TRIAGE]**
**Decision: PENDING**

[HUMAN REVIEW SIGN-OFF]
Reviewer: Pending Ophthalmologist Review
Notes:

NOTICE: Screening decision support only. Not certified for autonomous diagnosis.