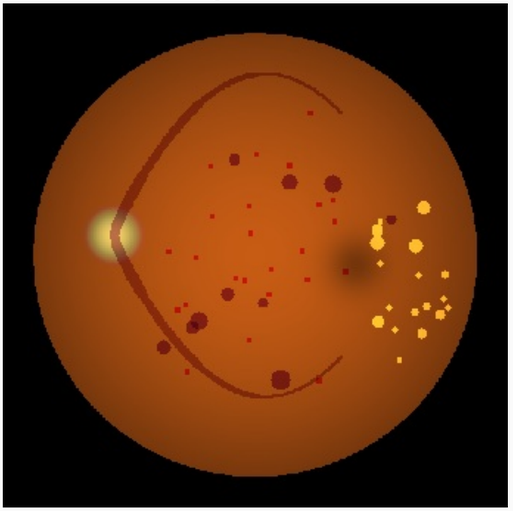
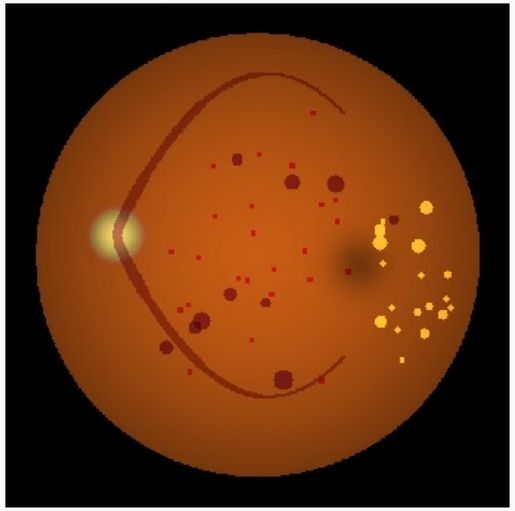
# DRISHTISETU | Offline Explainable AI Retinal Screening Report

**Case ID: DS-20260922-2E7A | Patient Pseudo-ID: P-1003 | Eye: OD | Date: 2026-09-22 04:24:01**

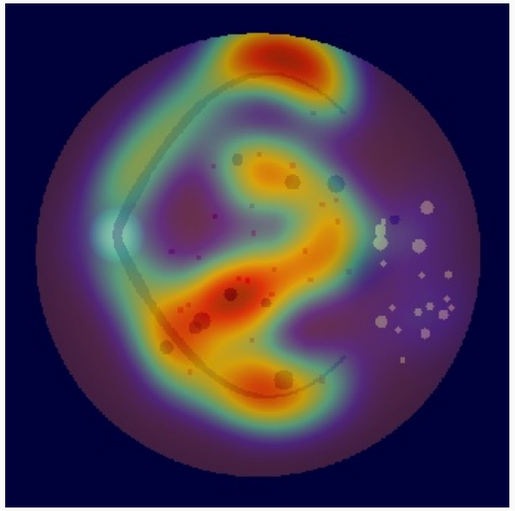
1. Original Fundus



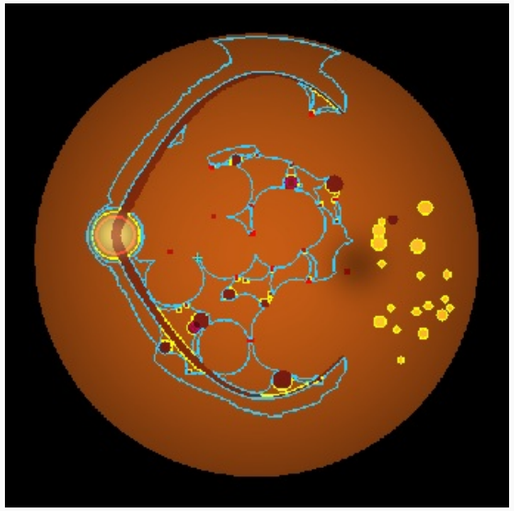
2. Preprocessed / Enhanced



3. Grad-CAM Attention



4. Lesion & Anatomy Map



**[IMAGE QUALITY]**
**Status: GOOD (Score: 100/100)**

**[AI PREDICTION]**
**Severity: Moderate NPDR (Level 2)**
**Referable DR: true**
**Calibrated Risk: 72.3%**
**Confidence: 35.8%**

[LESION EVIDENCE]
Microaneurysms: 13
Haemorrhages: 2
Hard Exudates: 32
Soft Exudates: 17

[VASCULAR BIOMARKERS]
Vessel Density: 16.6%

**[SAFETY GATING]**
**Status: HUMAN_REVIEW_REQUIRED**
**Uncertainty: 75.1%**
**OOD Flag: false**
**Human Review: true**

**[CLINICAL TRIAGE]**
**Decision: PENDING**

[HUMAN REVIEW SIGN-OFF]
Reviewer: Pending Ophthalmologist Review
Notes:

NOTICE: Screening decision support only. Not certified for autonomous diagnosis.