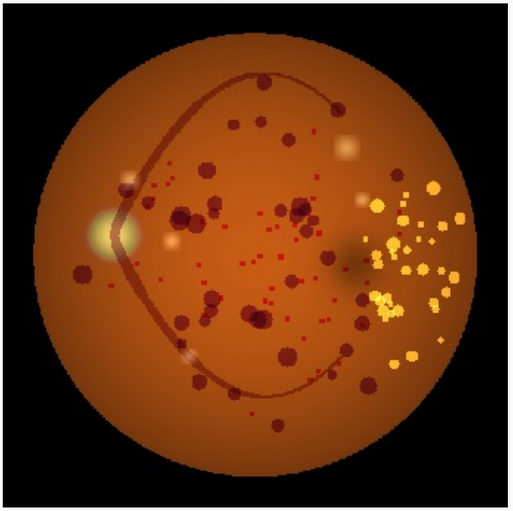
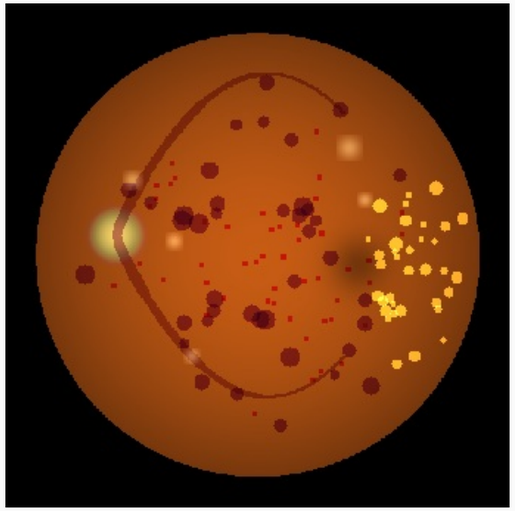
DRISHTISETU | Offline Explainable AI Retinal Screening Report

Case ID: DS-20260922-EB35 | Patient Pseudo-ID: P-1004 | Eye: OS | Date: 2026-09-22 04:24:10

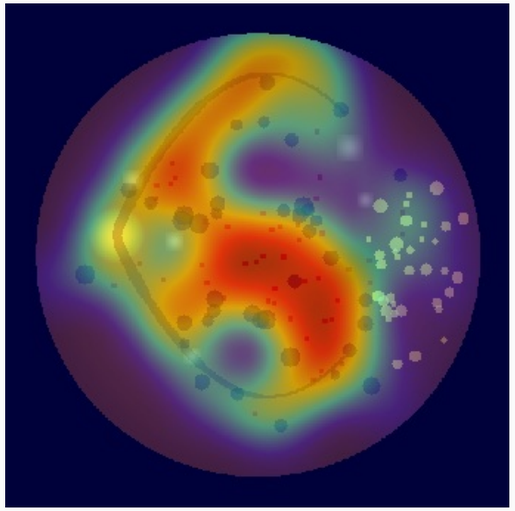
1. Original Fundus



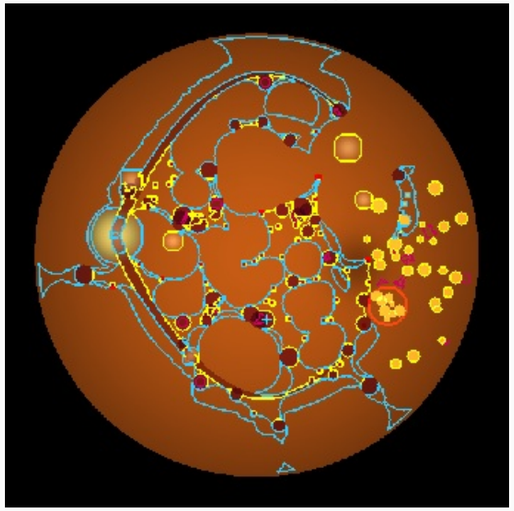
2. Preprocessed / Enhanced



3. Grad-CAM Attention



4. Lesion & Anatomy Map



[IMAGE QUALITY]
Status: GOOD (Score: 100/100)

[AI PREDICTION]
Severity: Moderate NPDR (Level 2)
Referable DR: true
Calibrated Risk: 72.3%
Confidence: 35.8%

[LESION EVIDENCE]
Microaneurysms: 30
Haemorrhages: 14
Hard Exudates: 59
Soft Exudates: 26

[VASCULAR BIOMARKERS]
Vessel Density: 16.8%

[SAFETY GATING]
Status: HUMAN_REVIEW_REQUIRED
Uncertainty: 75.1%
OOD Flag: false
Human Review: true

[CLINICAL TRIAGE]
Decision: PENDING

[HUMAN REVIEW SIGN-OFF]
Reviewer: Pending Ophthalmologist Review
Notes:

NOTICE: Screening decision support only. Not certified for autonomous diagnosis.