DRISHTISETU | Offline Explainable AI Retinal Screening Report
Case ID: DS-20260923-50FF | Patient Pseudo-ID: P-RURAL-042 | Eye: OD | Date: 2026-09-23 01:33:20

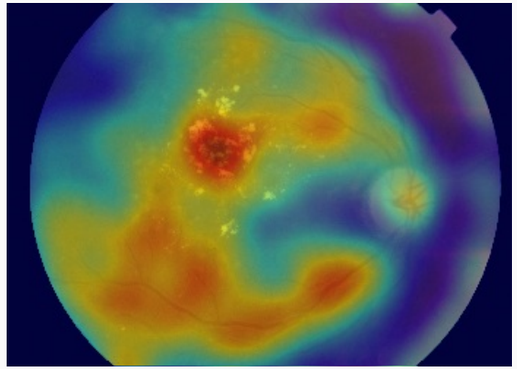
1. Original Fundus



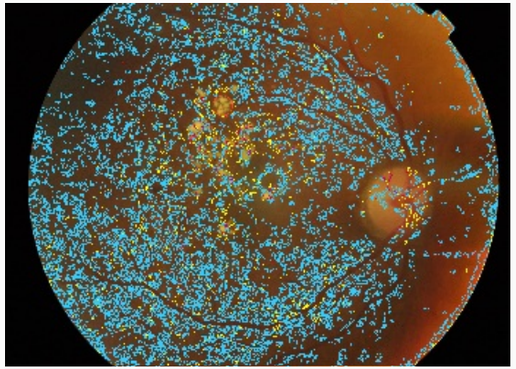
2. Preprocessed / Enhanced



3. Grad-CAM Attention



4. Lesion & Anatomy Map



[IMAGE QUALITY]
Status: GOOD (Score: 100/100)

[AI PREDICTION]
Severity: Severe NPDR (Level 3)
Referable DR: true
Calibrated Risk: 89.1%
Confidence: 35.8%

[LESION EVIDENCE]
Microaneurysms: 440
Haemorrhages: 114
Hard Exudates: 2174
Soft Exudates: 1976

[VASCULAR BIOMARKERS]
Vessel Density: 13.4%

[SAFETY GATING]
Status: HUMAN_REVIEW_REQUIRED
Uncertainty: 65.1%
OOD Flag: false
Human Review: true

[CLINICAL TRIAGE]
Decision: PENDING

[HUMAN REVIEW SIGN-OFF]
Reviewer: Pending Ophthalmologist Review
Notes:

NOTICE: Screening decision support only. Not certified for autonomous diagnosis.