DRISHTISETU | Offline Explainable AI Retinal Screening Report
Case ID: DS-20260923-E963 | Patient Pseudo-ID: P-LIVE-D3889 | Eye: OS | Date: 2026-09-23 04:37:43

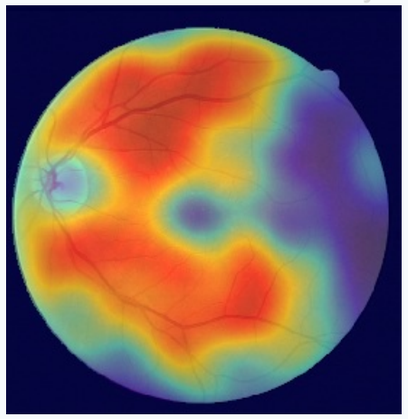
1. Original Fundus Capture



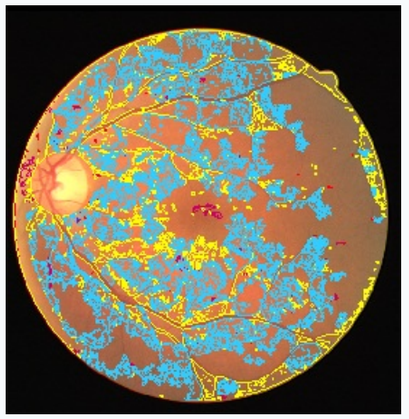
2. Native Retinal Field



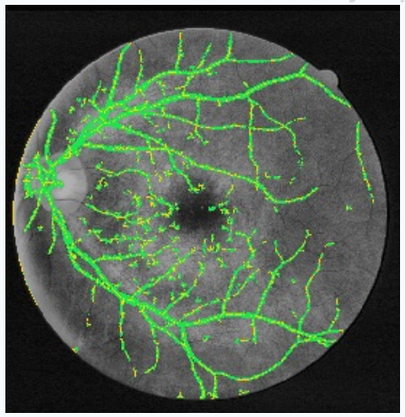
3. Grad-CAM Attention Saliency



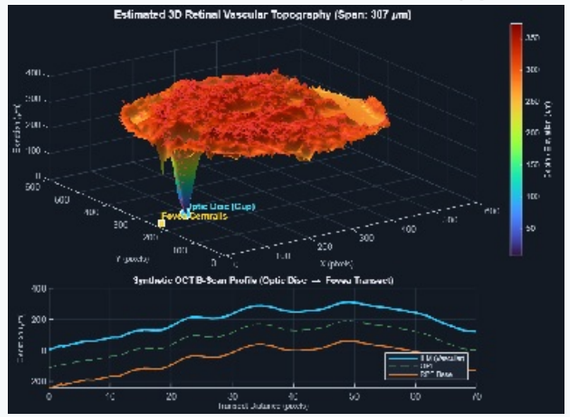
4. Lesion Biomarker Localization



5. Retinal Vascular Tree & Density Map



6. Estimated 3D Retinal Vascular Visualization (Span: 387 μm)



[IMAGE QUALITY]
Status: GOOD (Score: 100/100)

[AI PREDICTION]
Severity: Moderate NPDR (Level 2)
Referable DR: true
Calibrated Risk: 72.3%
Confidence: 35.8%

[QUANTITATIVE LESIONS (M06)]
Total Count: 765 | Total Area: 113012 pixels
MA: 102 | HE: 15 | EX: 326 | SE: 82
Macular Threat (<1 DD to Fovea): 21
Quadrants: ST:227 IT:533 SN:0 IN:5
Vessel Density: 14.6%

[SAFETY GATING]
Status: HUMAN_REVIEW_REQUIRED
Uncertainty: 75.1%
OOD Flag: false
Review Req: true

[CLINICAL TRIAGE]
Triage: PENDING

[HUMAN REVIEW SIGN-OFF]
Reviewer: Pending Ophthalmologist Review
Notes:

NOTICE: Offline Screening decision support. Clinician sign-off mandatory.