DRISHTISETU | Offline Explainable AI Retinal Screening Report

Case ID: DS-20260923-926A | Patient Pseudo-ID: REP-TEST-001 | Eye: OD | Date: 2026-09-23 06:38:12

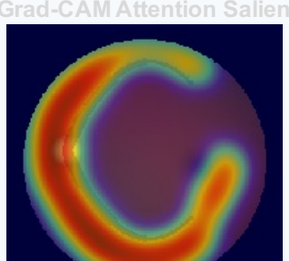
1. Original Fundus Capture



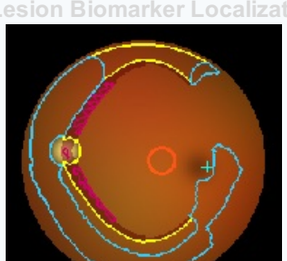
2. Native Retinal Field



3. Grad-CAM Attention Saliency



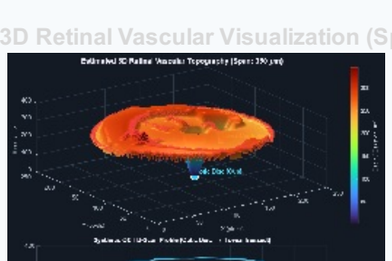
4. Lesion Biomarker Localization



5. Retinal Vascular Tree & Density Map



6. Estimated 3D Retinal Vascular Visualization (Span: 350 μm)



[IMAGE QUALITY]
Status: GOOD (Score: 100/100)

[AI PREDICTION]
Severity: Moderate NPDR (Level 2)
Referable DR: true
Calibrated Risk: 72.3%
Confidence: 35.8%

[QUANTITATIVE LESIONS (M06)]
Total Count: 8 | Total Area: 14290 pixels
MA: 0 | HE: 4 | EX: 2 | SE: 2
Macular Threat (<1 DD to Fovea): 0
Quadrants: ST:0 IT:0 SN:5 IN:3
Vessel Density: 16.9%

[SAFETY GATING]
Status: HUMAN_REVIEW_REQUIRED
Uncertainty: 75.1%
OOD Flag: false
Review Req: true

[CLINICAL TRIAGE]
Triage: PENDING

[HUMAN REVIEW SIGN-OFF]
Reviewer: Pending Ophthalmologist Review
Notes:

NOTICE: Offline Screening decision support. Clinician sign-off mandatory.