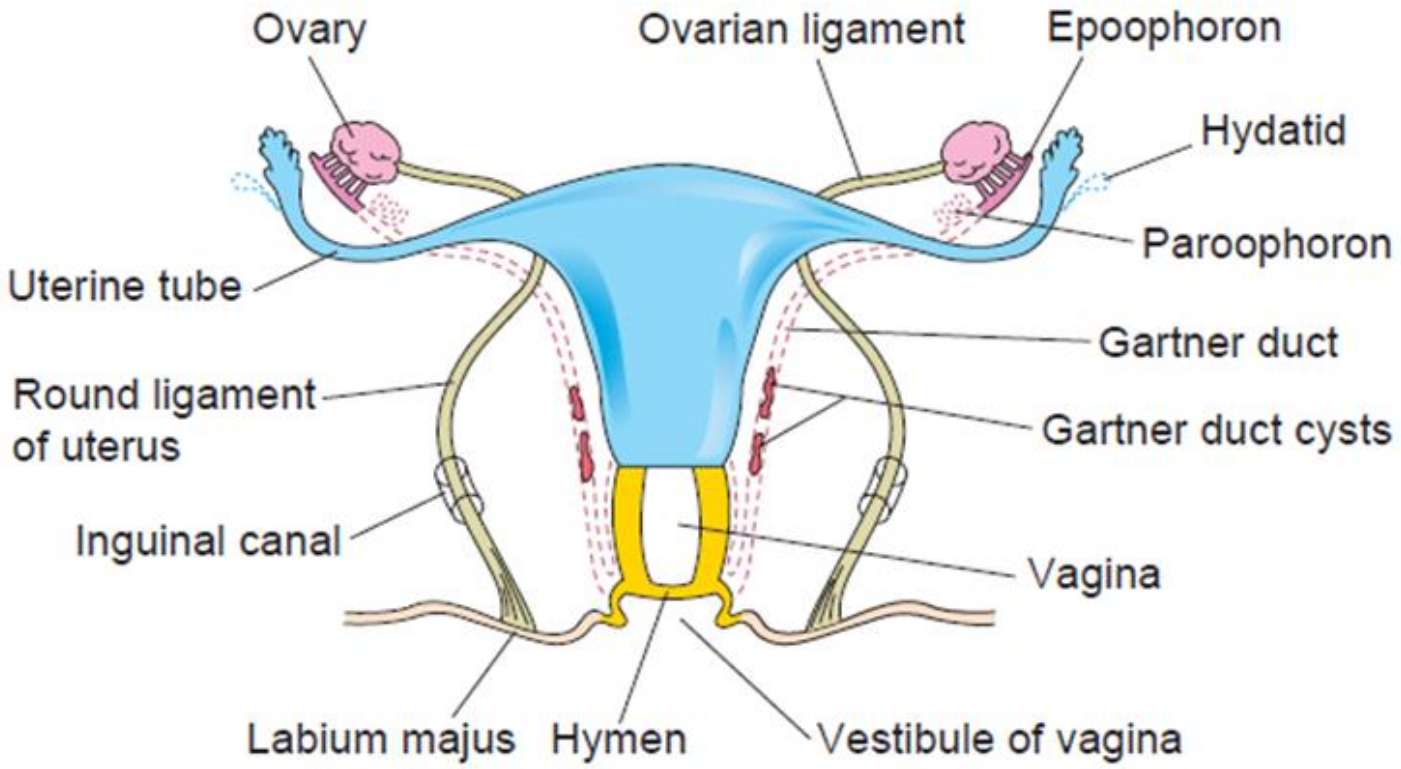
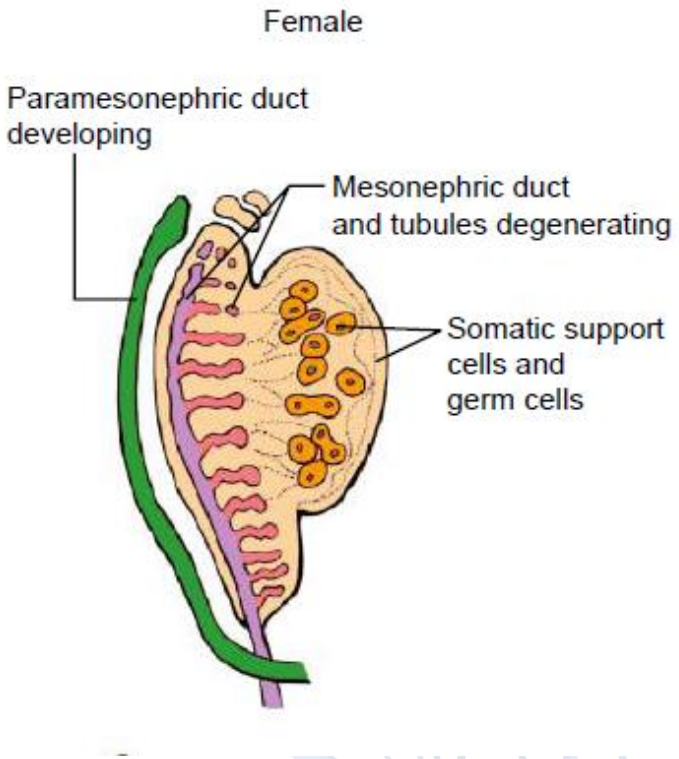
Mesonephric duct and tubules in female

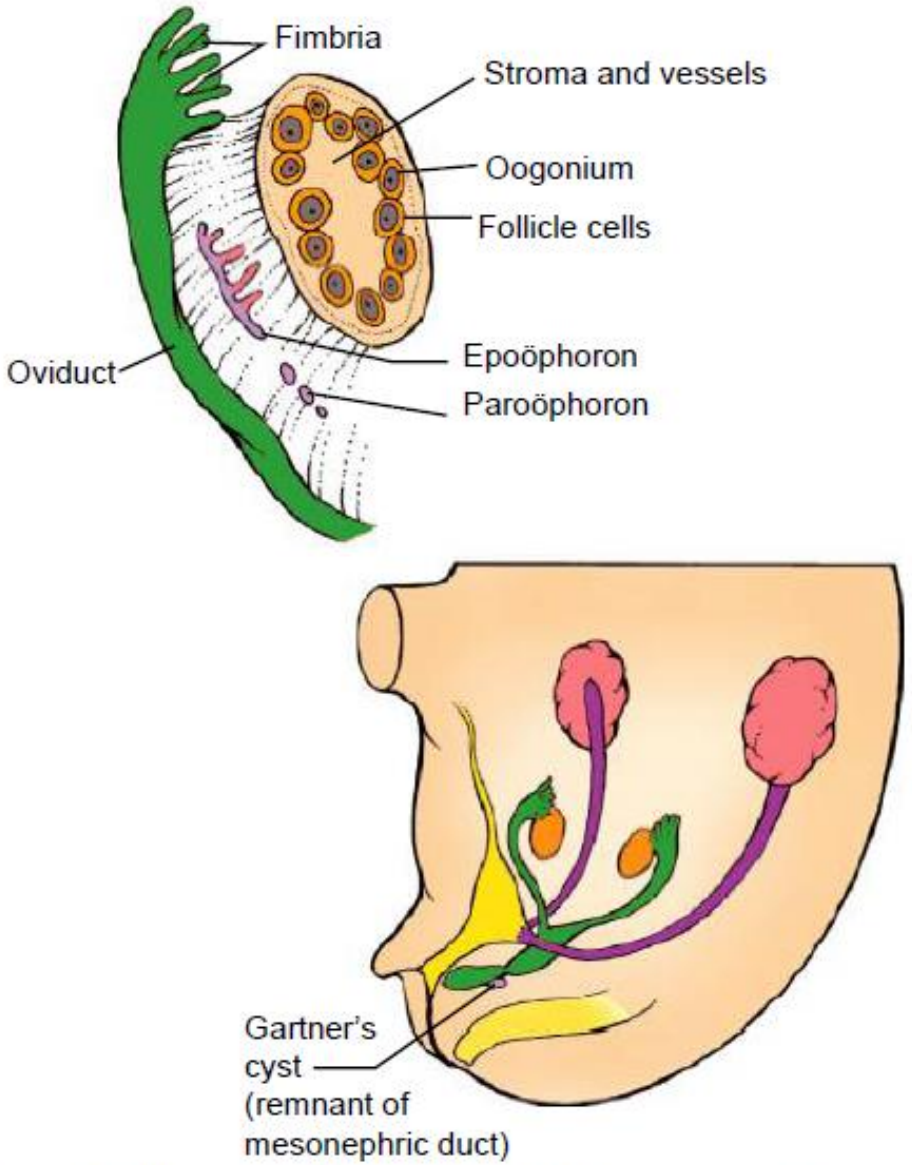
- The mesonephric duct degenerates except for Gartner's duct.
- The mesonephric tubules degenerate except epoophron and paroophron (in the broad ligament).



ANU MEDICAL SCHOOL PROGRAM

Mesonephric duct and tubules in female





ANU MEDICAL SCHOOL PROGRAM