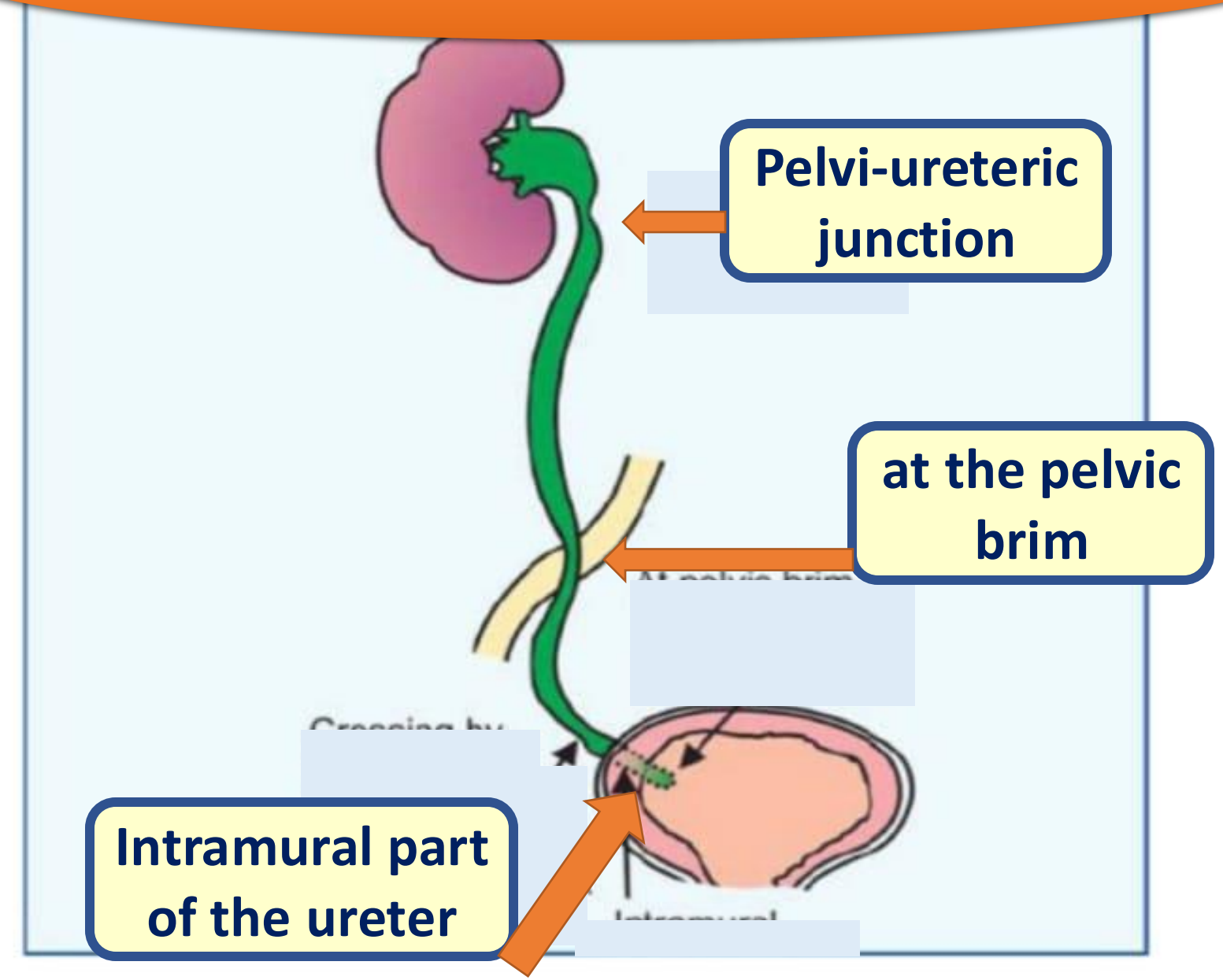
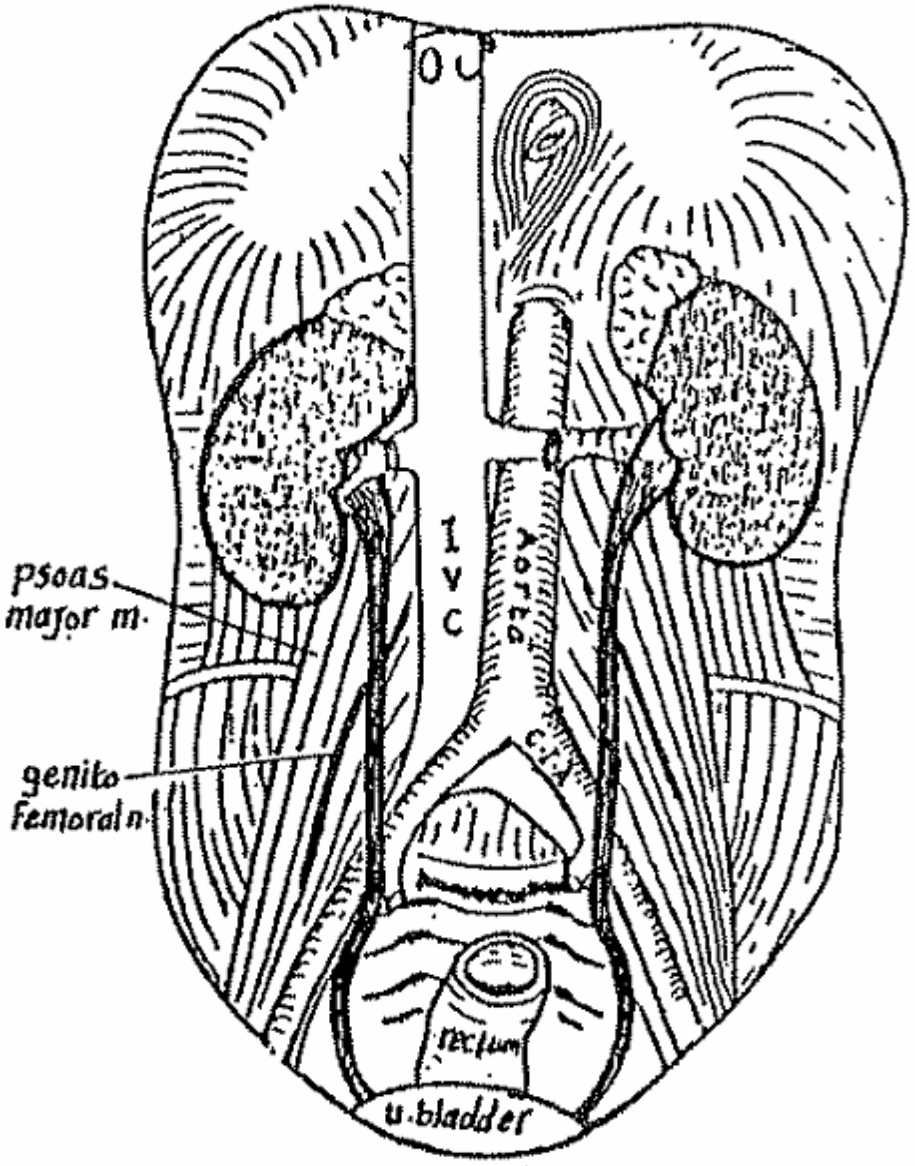
Sites of ureteric constrictions

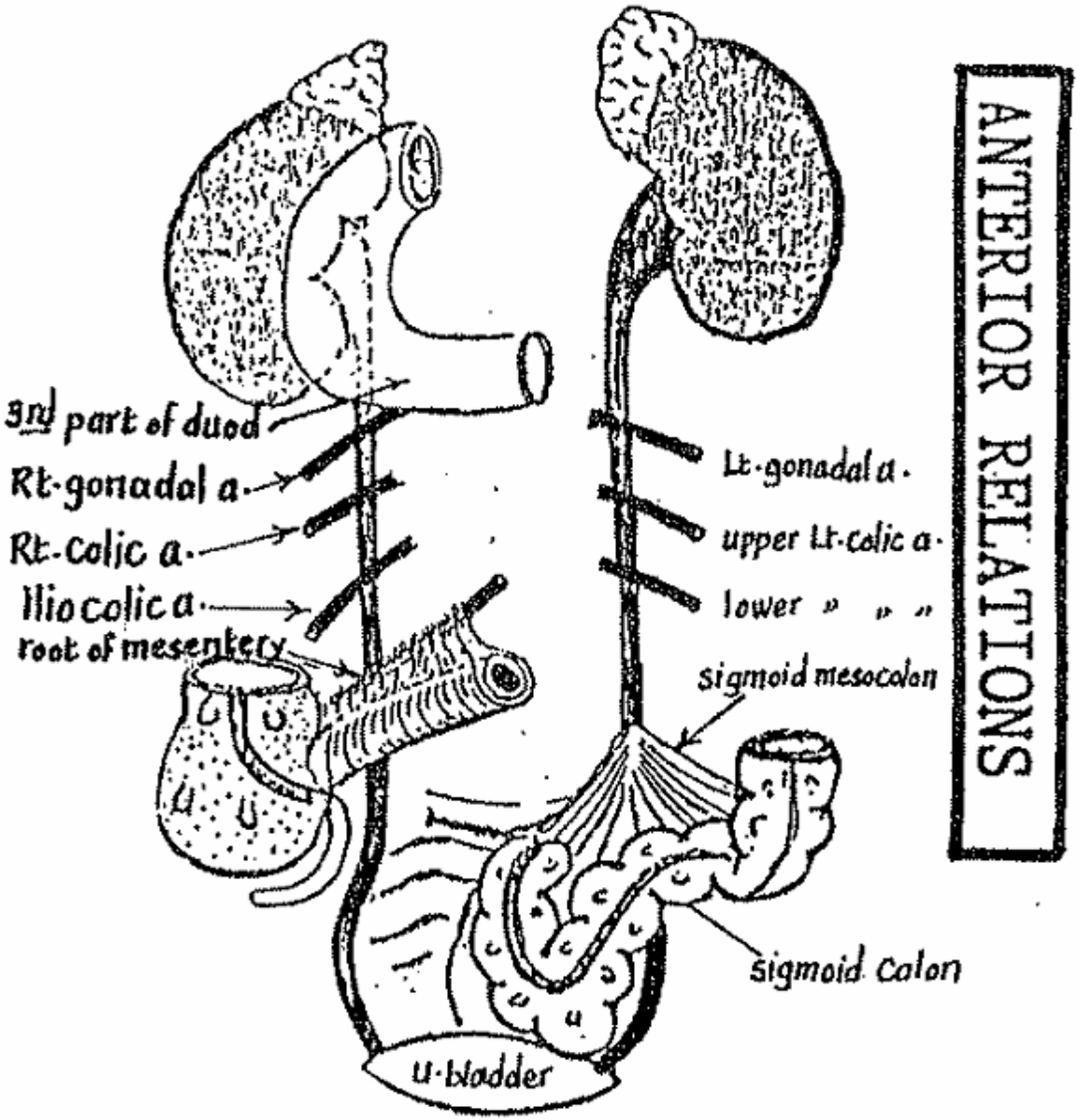


A. Abdominal Part:

POSTERIOR RELATIONS



ANTERIOR RELATIONS

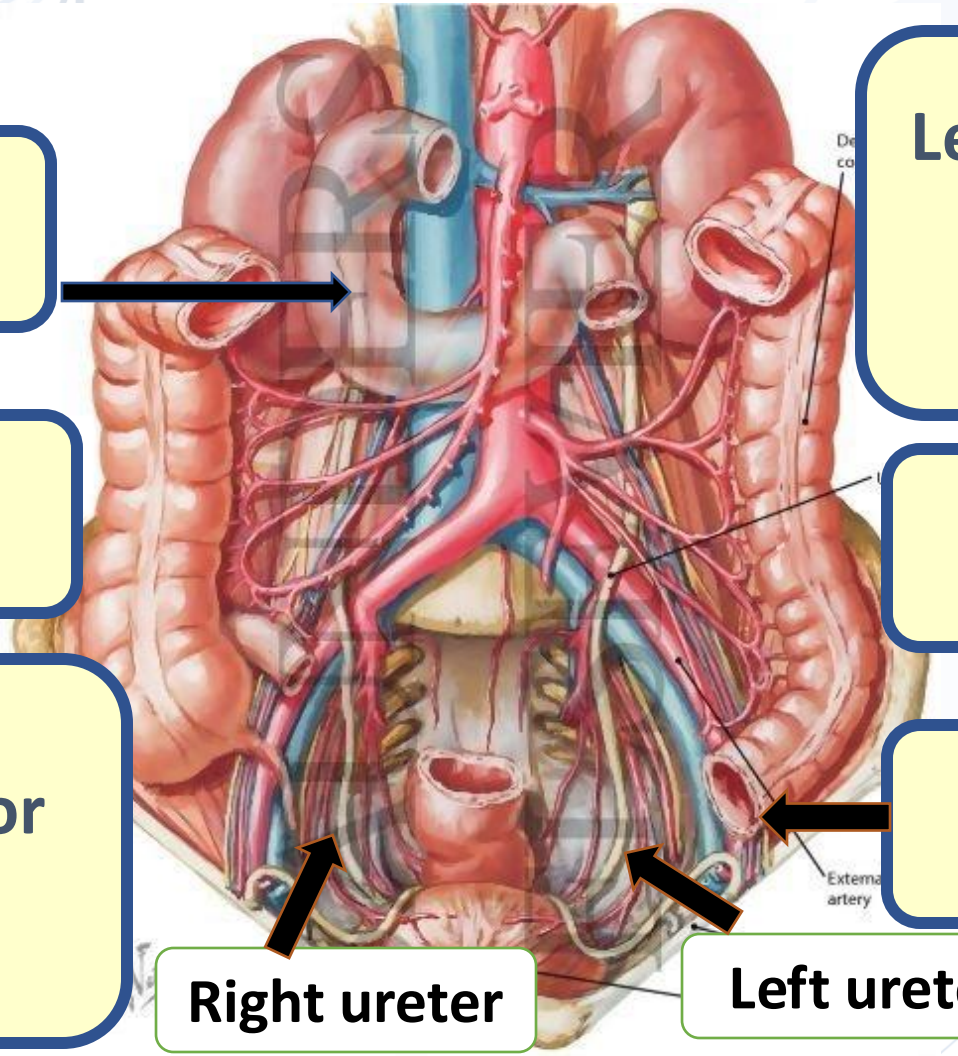


Anterior relation of the ureter

Duodenum

Small intestine

Right testicular or ovarian arteries.



Left testicular or ovarian arteries.

Small intestine

Sigmoid colon

Ureter

Relations of the ureters:

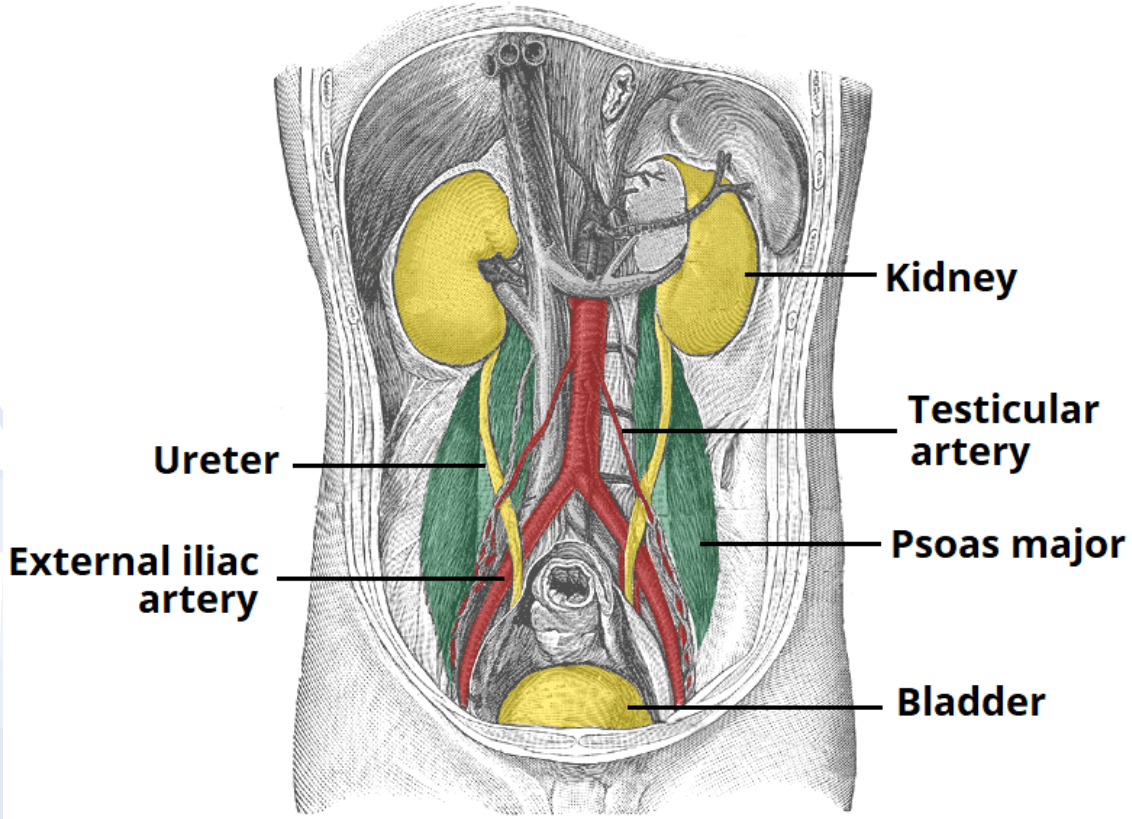
	Right	Left
Anterior	• Duodenum. • Small intestine. • Right testicular or ovarian arteries.	• Small intestine. • Sigmoid colon. • Left testicular or ovarian arteries.

ANU MEDICAL SCHOOL PROGRAM

Posterior relation of the ureter

Posterior relations:

- psoas major muscle
- Genitofemoral nerve



© TeachMeAnatomy.info

ALEXANDRIA NATIONAL UNIVERSITY
ANU MEDICAL SCHOOL PROGRAM