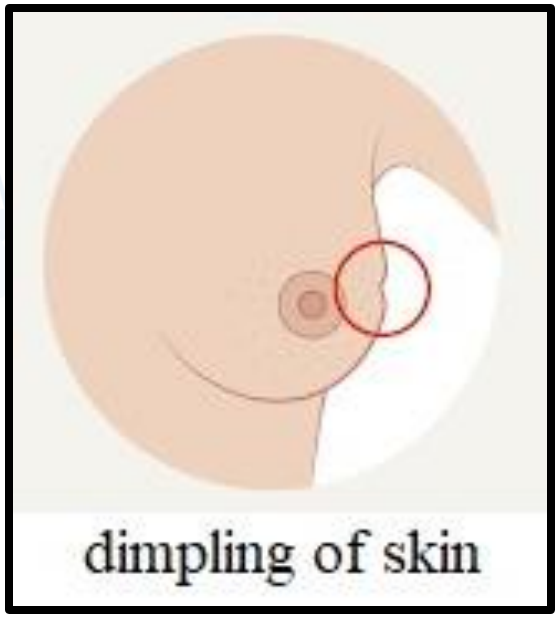
Clinical notes

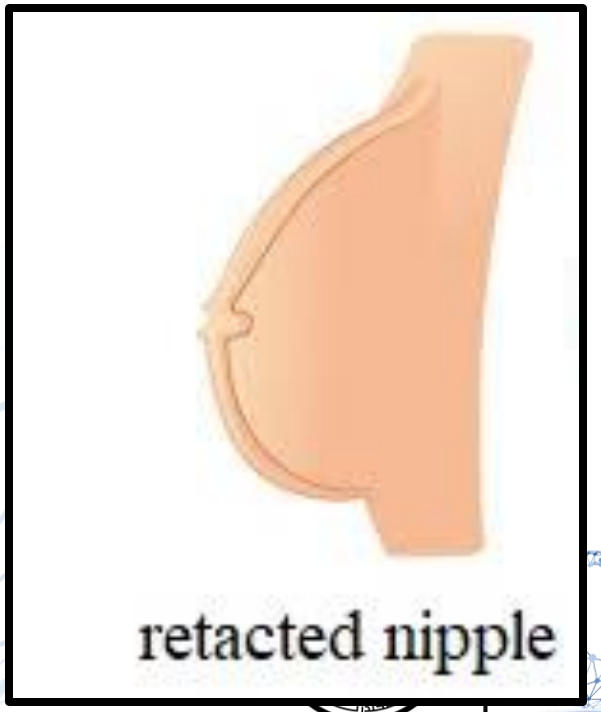
1- Cancer breast:

- Is one of the common malignant tumors in females. The diagnostic signs are :

a. Dimpling of the skin : due to invasion and shortening of the suspensory ligaments.

b. Inversion (retraction) of the nipple : due to invasion and shortening of the lactiferous ducts.


dimpling of skin


retacted nipple

ANU MEDICAL SCHOOL PROGRAM

Clinical notes

- **Peau d’ orange:** due to blockage of the lymphatics and lymph could not be drained so that skin of the breast becomes thick, edematous and pitted resembling the skin of an orange.

- **Fixation of the breast :** due to invasion of the underlying structures

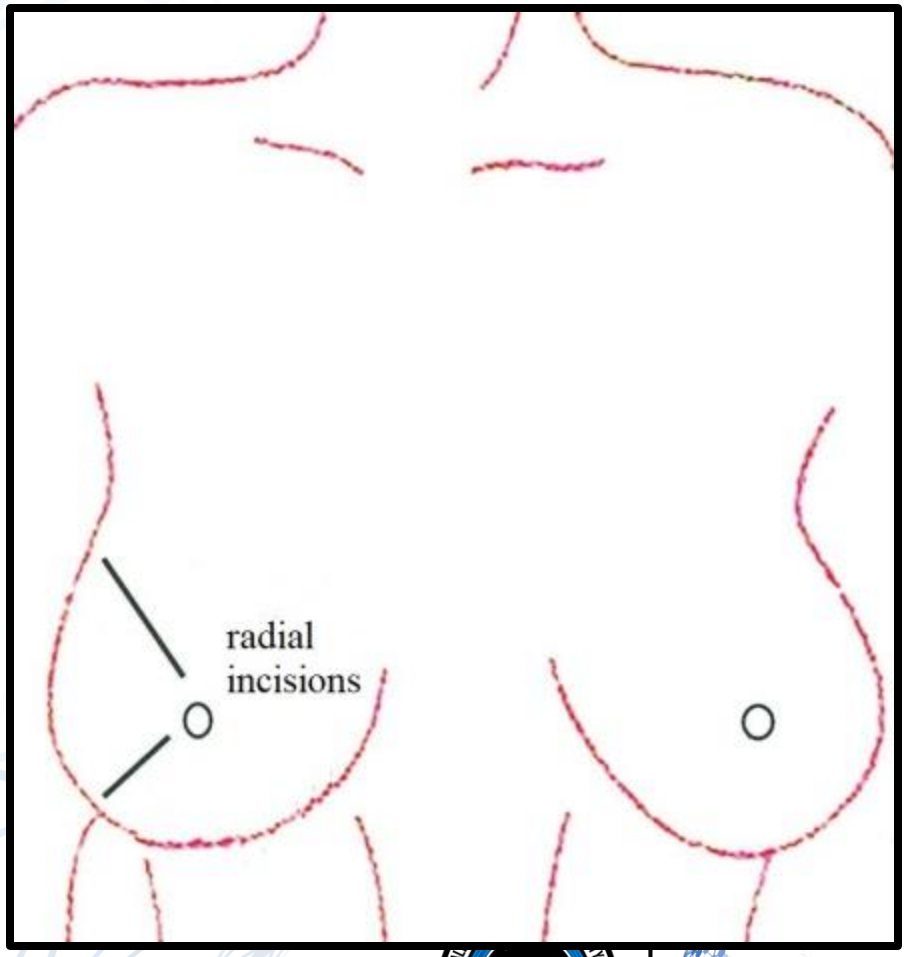


ANU MEDICAL SCHOOL PROGRAM

Clinical notes

2- Breast abscess should be incised radially to minimize injury of the lactiferous ducts.

3- Gynecomastia is enlargement of the male breast.



ANU
MEDICAL
SCHOOL
PROGRAM